# Spot test Repro I



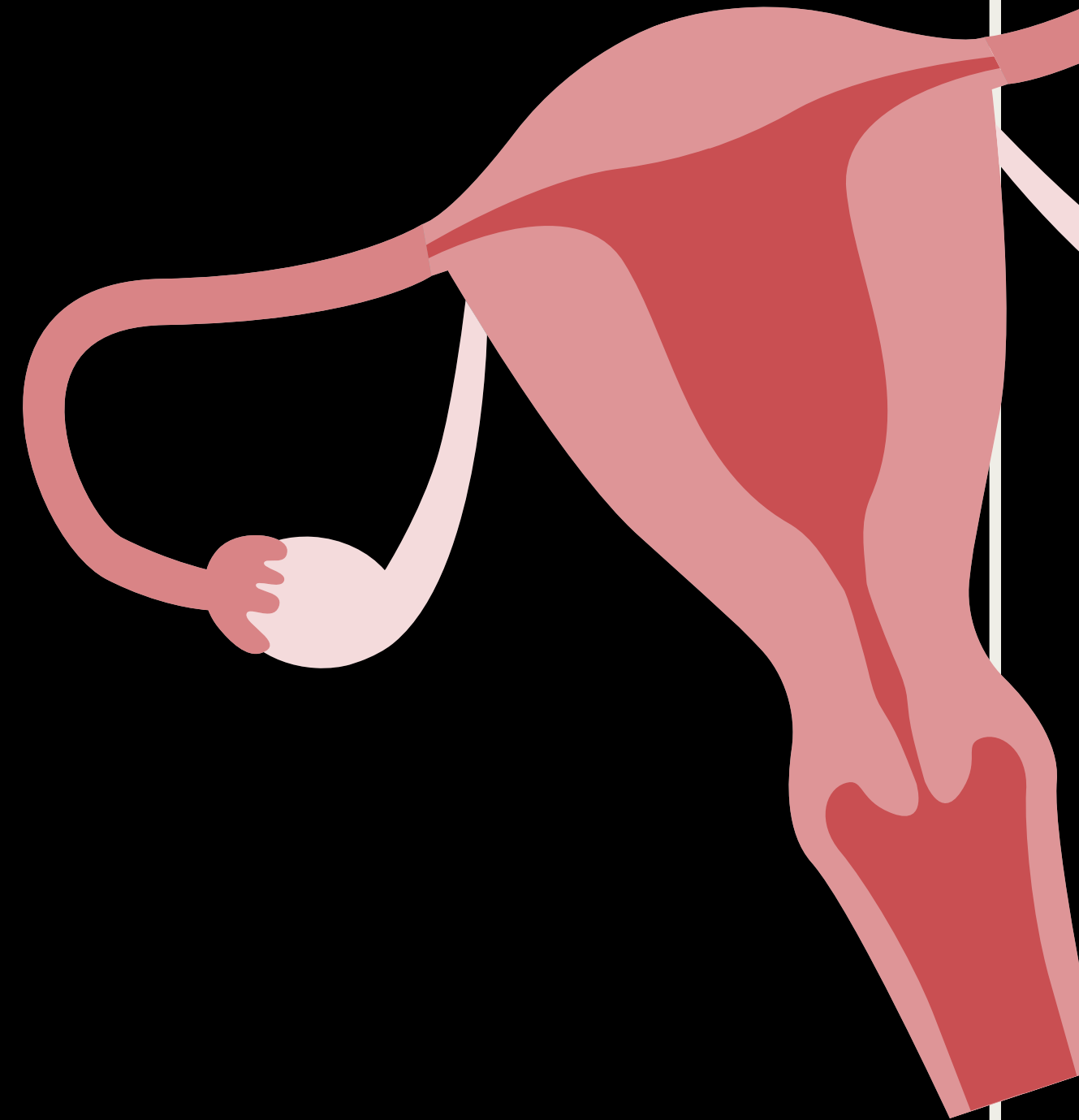

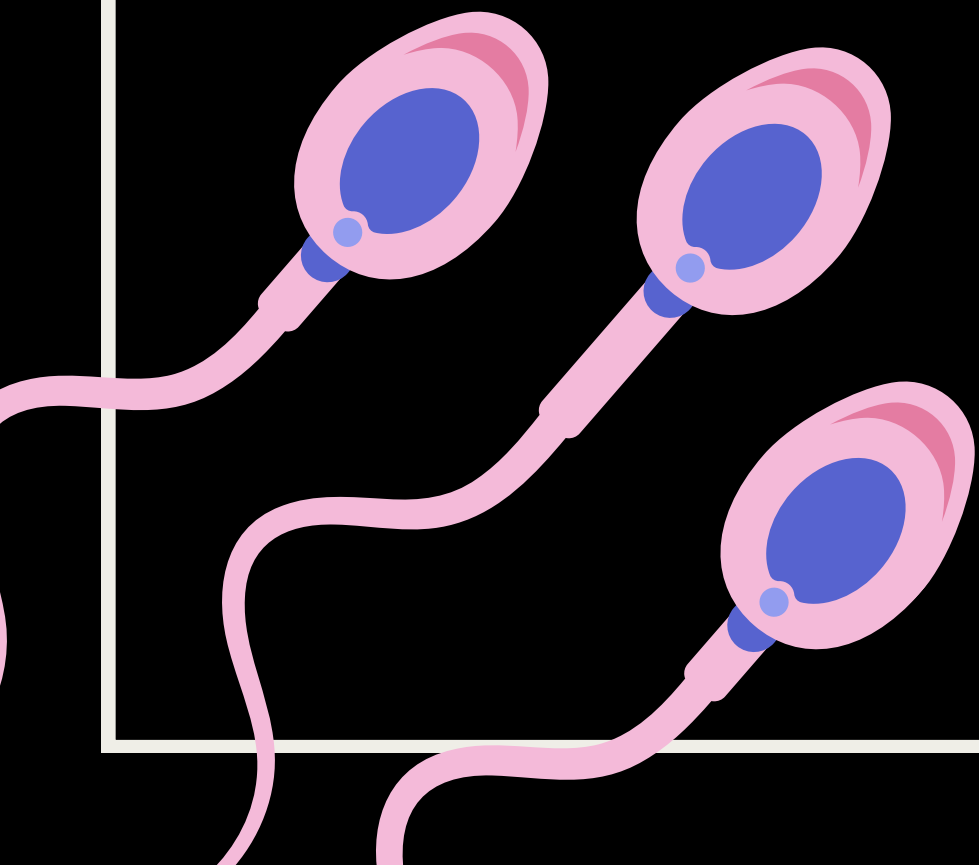

Academic 80 <3

# 01

A



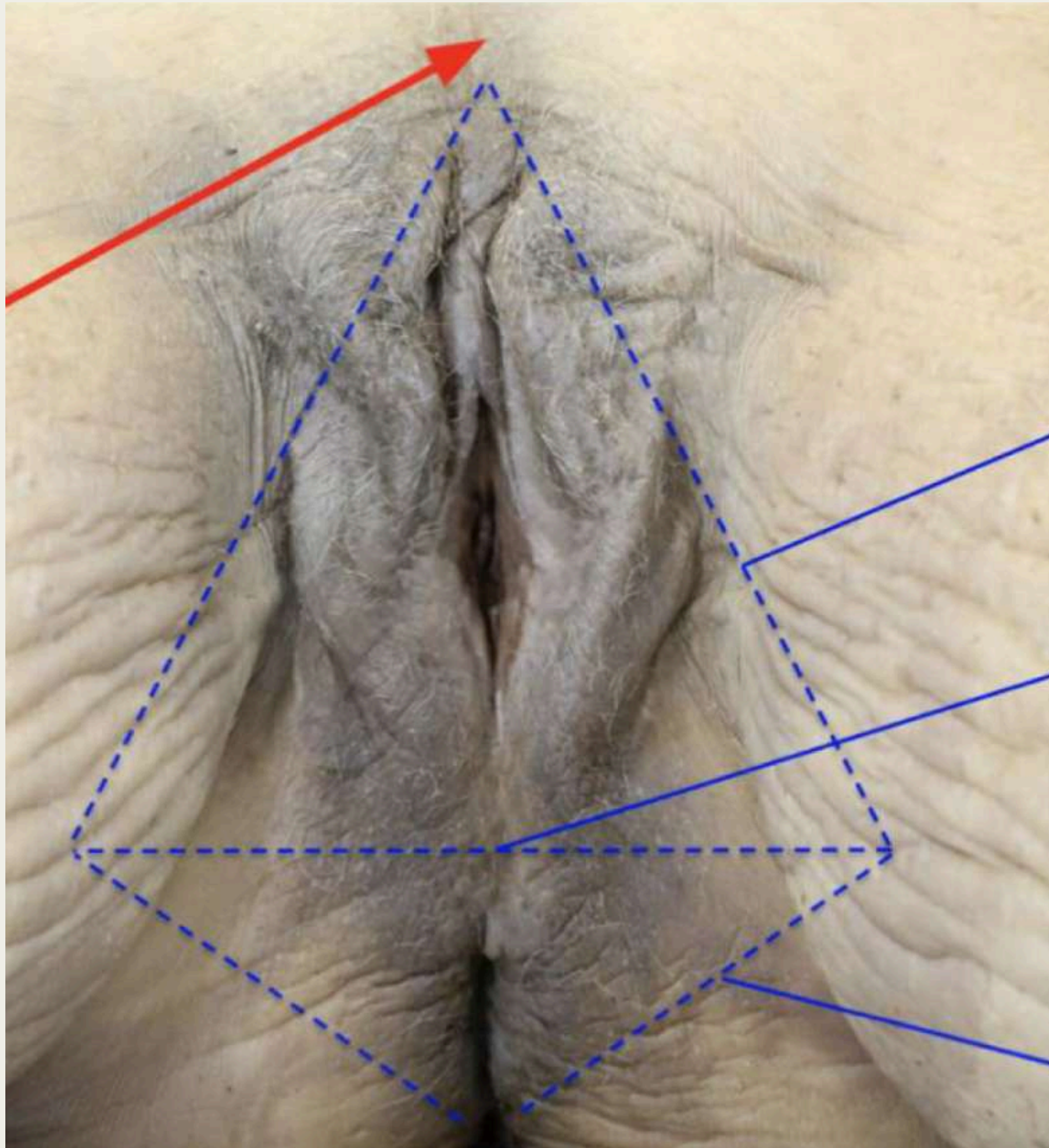

## Q1 Identify area A

1. Mons pubis
2. Labia majora
3. Labia minora
4. Glans of Clitoris

## Q2 What is its innervation?

1. Pudendal nerve
2. Iliohypogastric nerve
3. Ilioinguinal nerve
4. Genitofemoral nerve



# 02



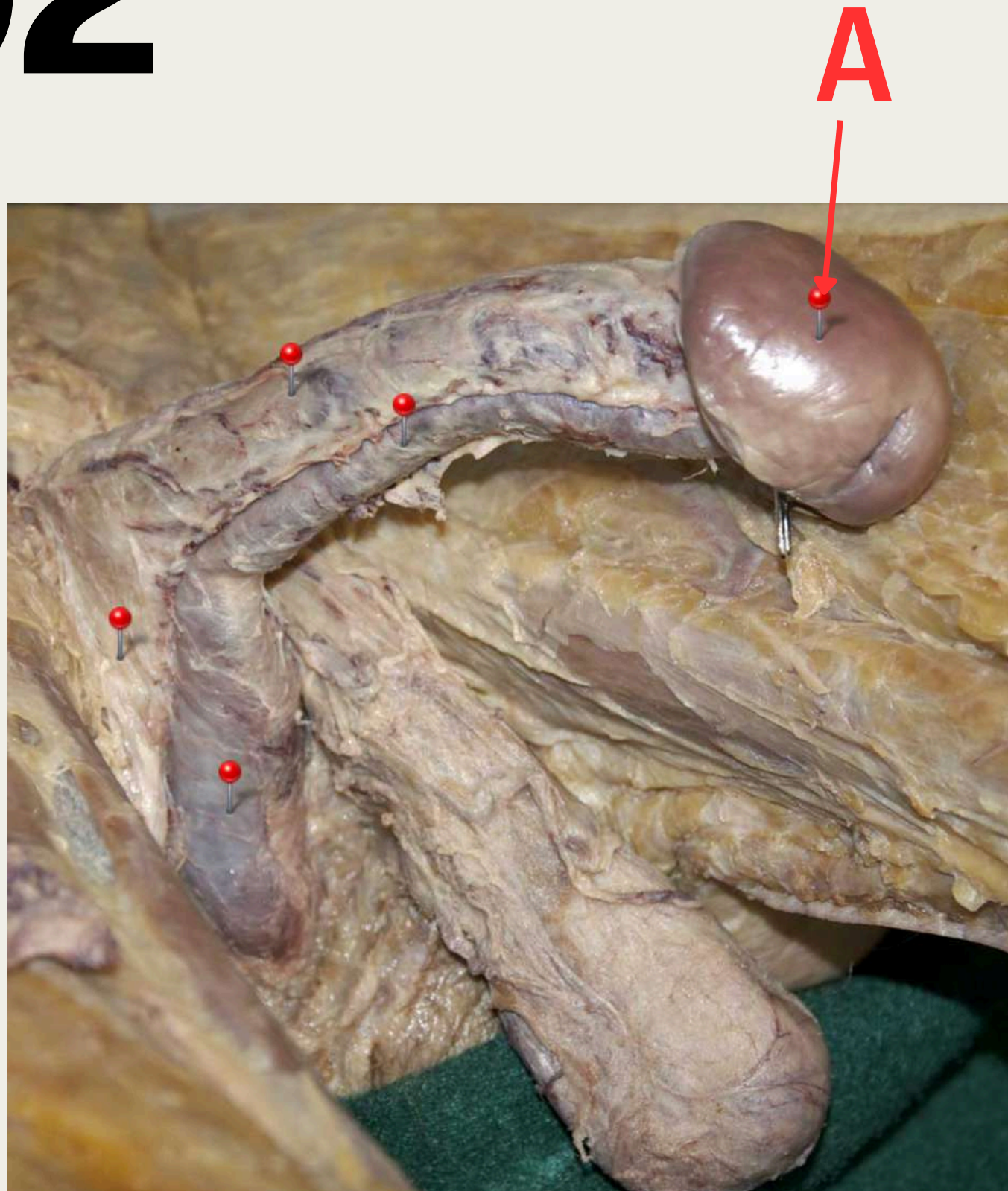

## Q1 Identify structure A

1. Glands penis
2. Glans penis
3. Prepuce
4. Bulb of penis

## Q2 What is its innervation?

1. Ilioinguinal nerve
2. Dorsal nerve of the penis
3. Pudendal nerve
4. Inferior hypogastric nerve



# 03

## A



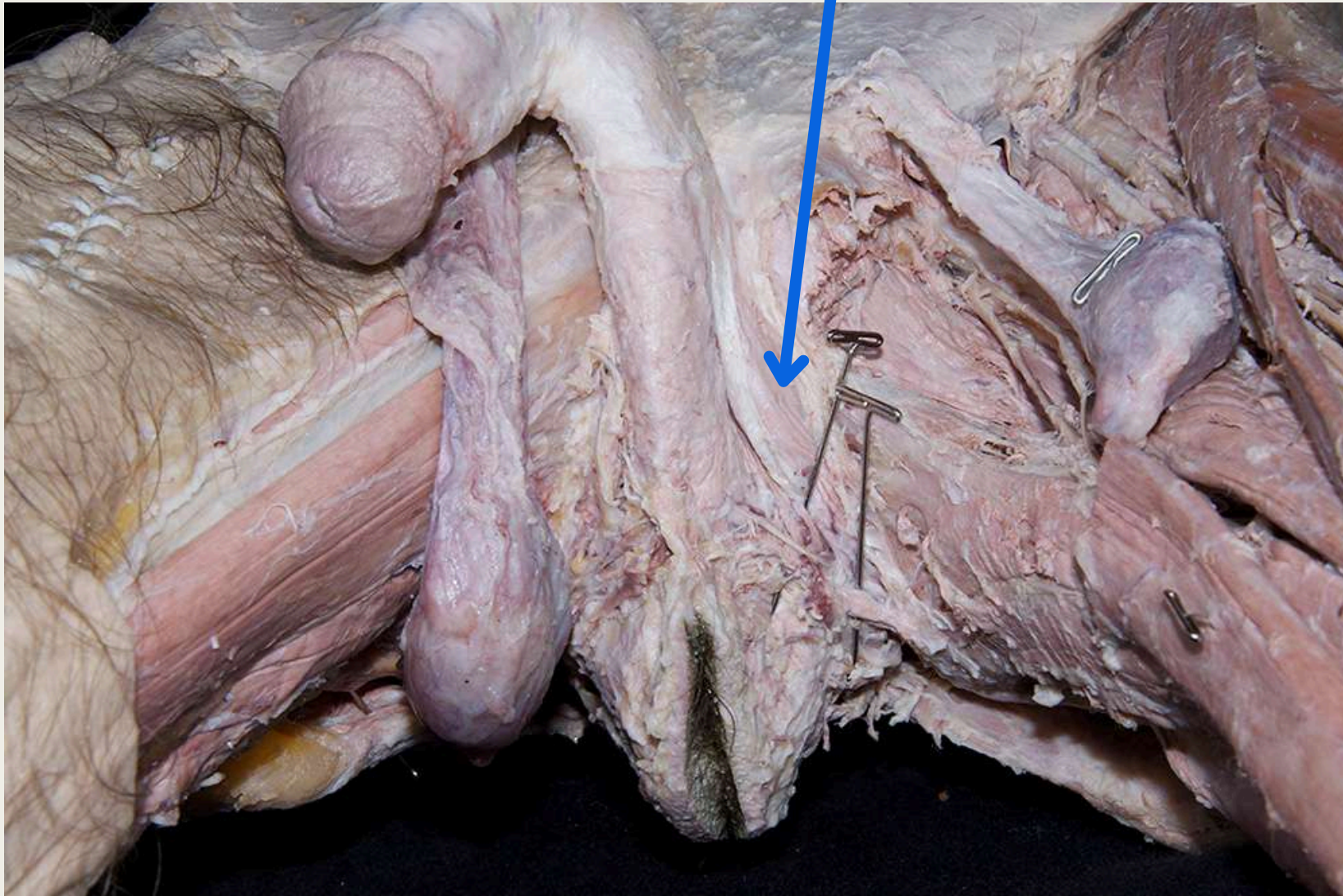

### Q1 Identify structure A

1. Corpus cavernosum
2. Corpus spongiosum
3. Bulbospongiosus
4. Ischiocavernosus

### Q2 What is its function?

1. Compresses the urethra during ejaculation
2. Assists in maintaining erection by pushing blood from the root.
3. Acts as a primary sphincter of anus
4. Supports perineal body



# 04



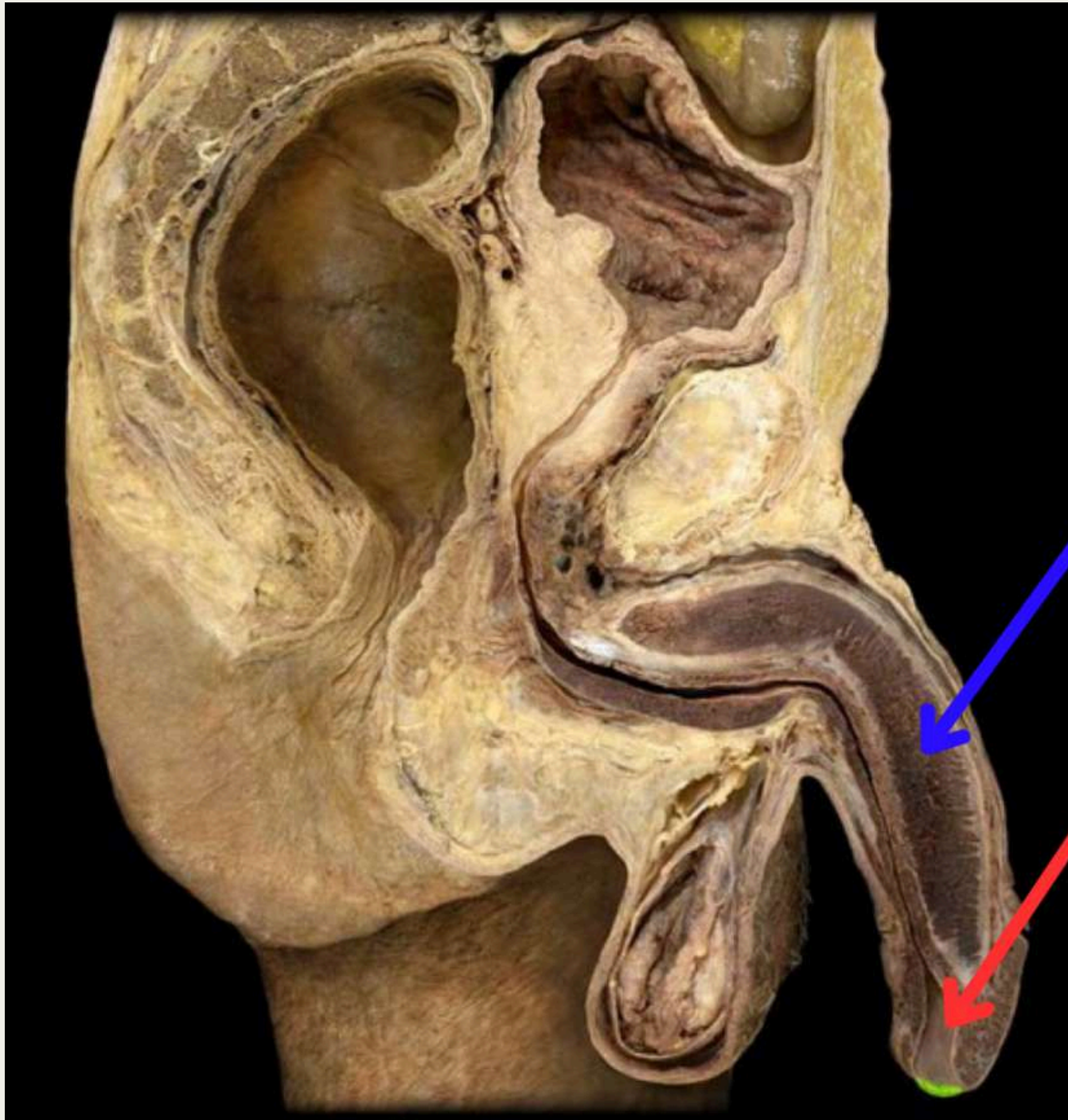

A

B

## Q1 Identify structure A

1. Corpus cavernosum
2. Corpus spongiosum
3. Bulbospongiosus
4. Ischiocavernosus

## Q2 Identify structure B

1. Corpus cavernosum
2. Corpus spongiosum
3. Penile urethra
4. Fossa navicularis



# 05

A



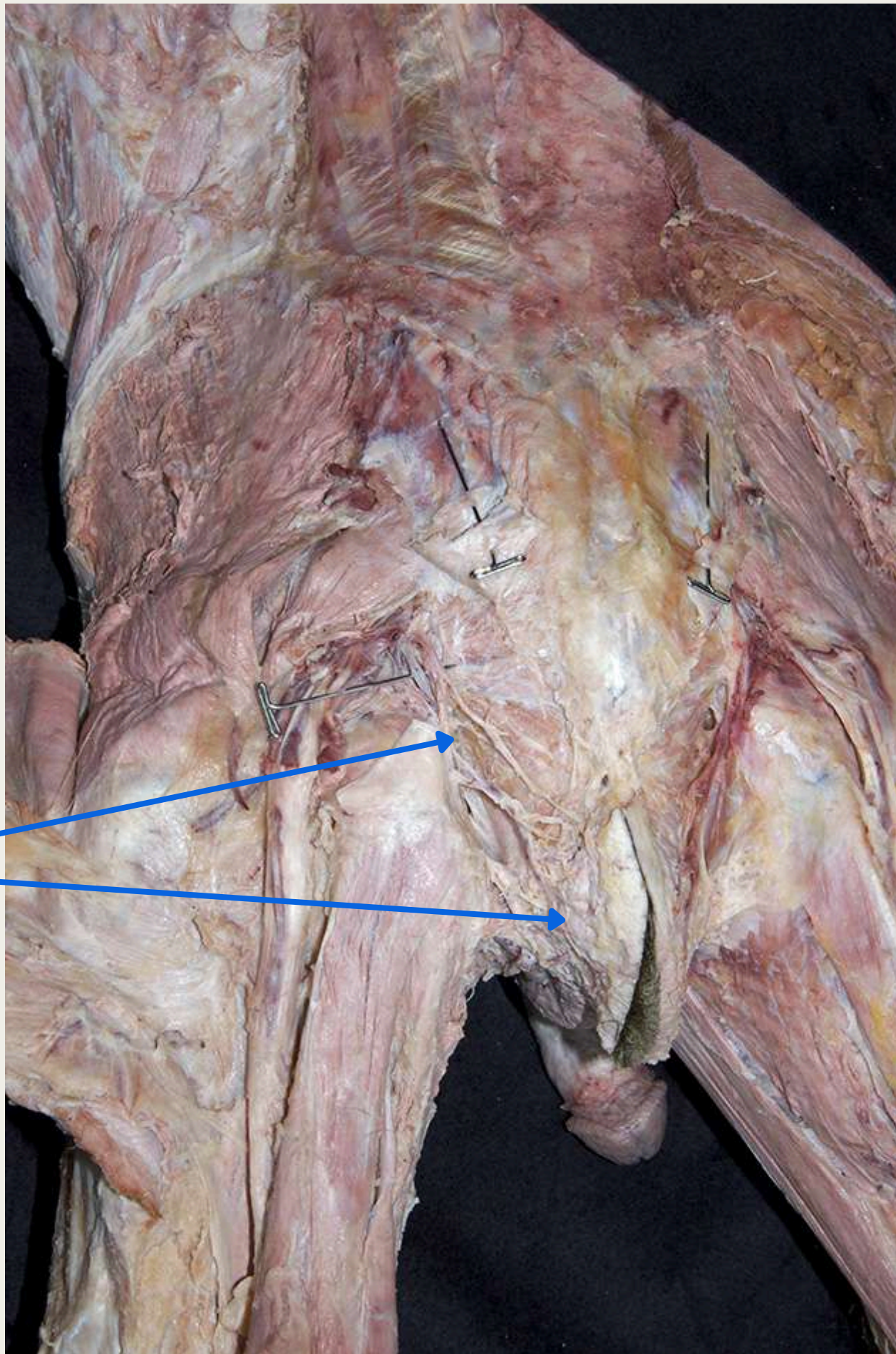

## Q1 Identify space A

1. Superficial perineal pouch
2. Ischioanal fossa
3. Deep perineal pouch
4. Urogenital triangle

## Q2 Identify roof of space A

1. Pelvic diaphragm
2. Perineal membrane
3. Urogenital diaphragm
4. Thoracic diaphragm



# 06

## A



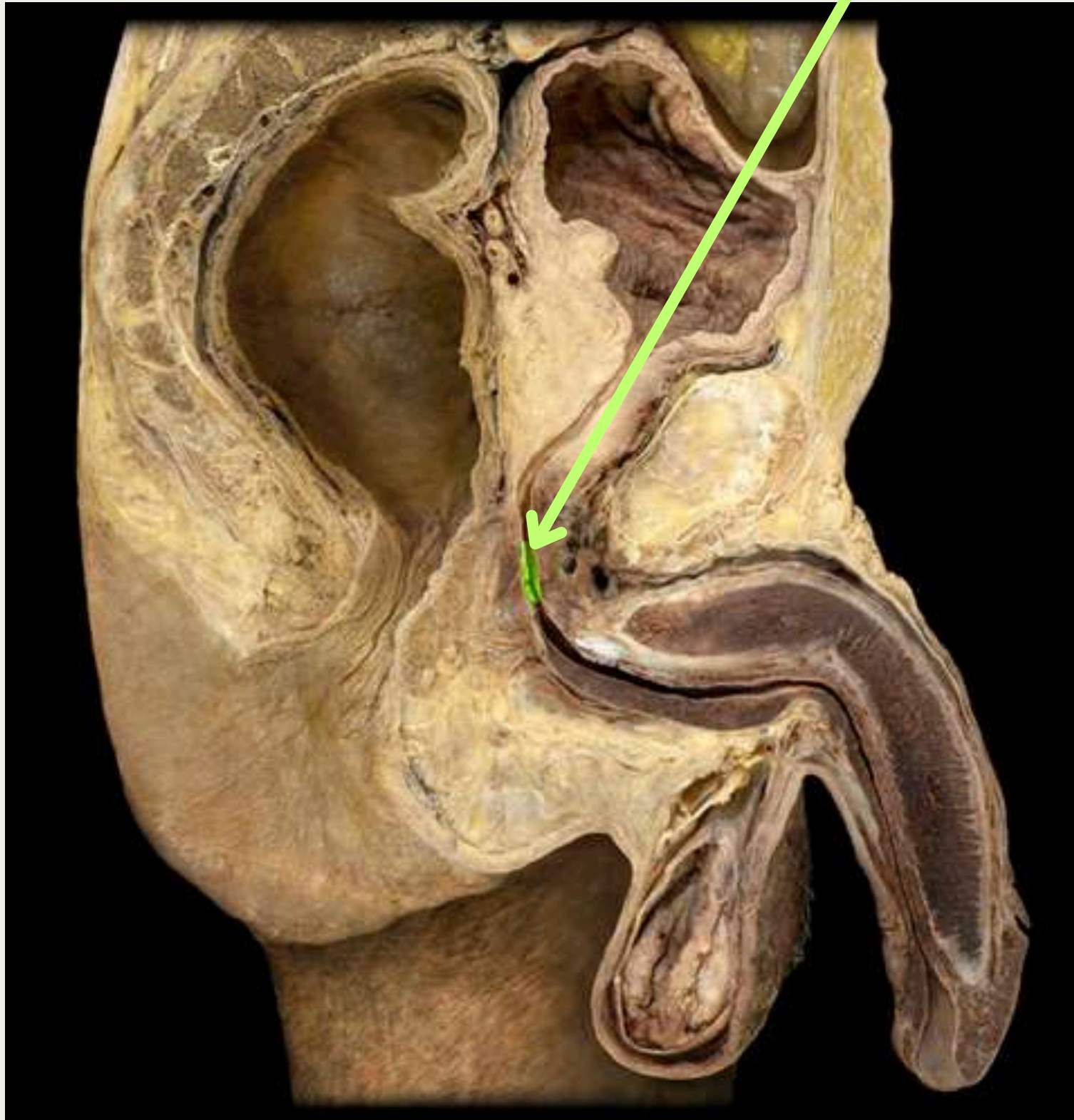

### Q1 Identify structure A

1. External urethral sphincter
2. Internal urethral sphincter
3. Deep transverse perineal muscle
4. Detrusor muscle

### Q2 What is its innervation?

1. Pudendal nerve
2. Iliohypogastric nerve
3. Ilioinguinal nerve
4. Genitofemoral nerve

# 07

A



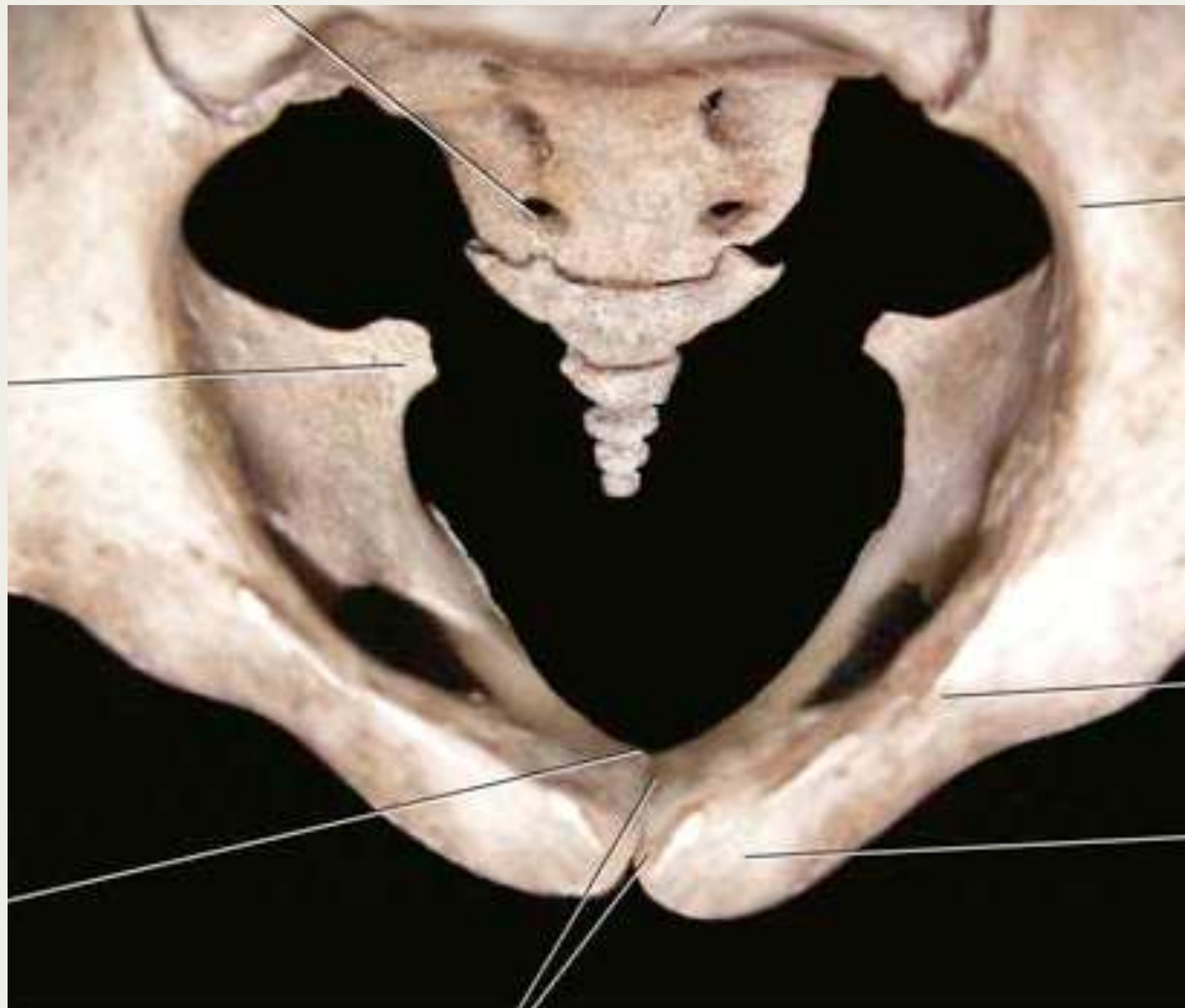

## Q1 Identify structure A

1. Ischial tuberosity
2. Ischial spine
3. ASIS
4. AIIS

## Q2 Is this structure used in the pudendal nerve block?

1. Yes
2. No



# 08



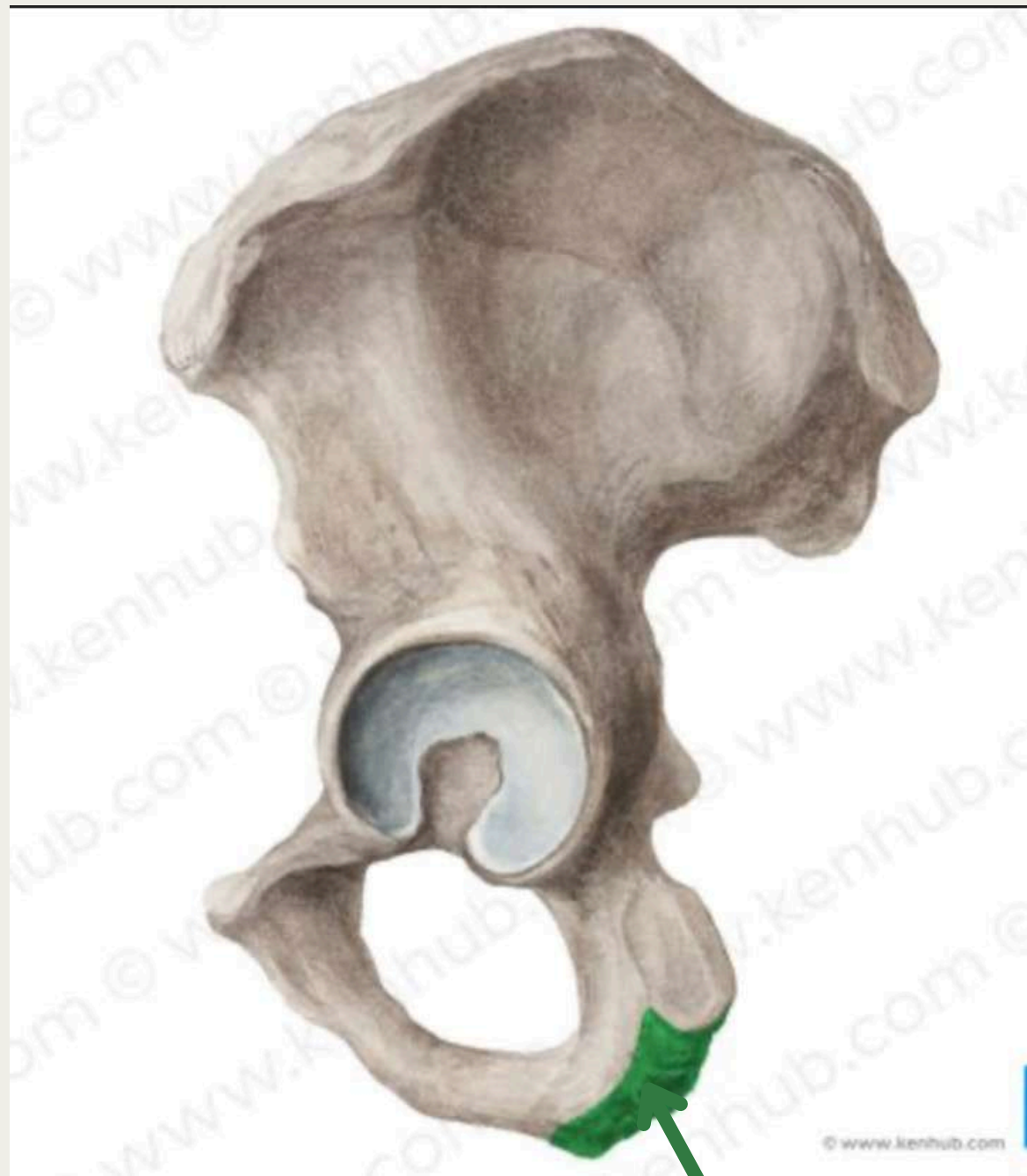

## Q1 Identify structure A

1. Ischial tuberosity
2. Ischial spine
3. ASIS
4. AIIS

## Q2 Is this structure used for pelvimetry?

1. Yes
2. No

# 09



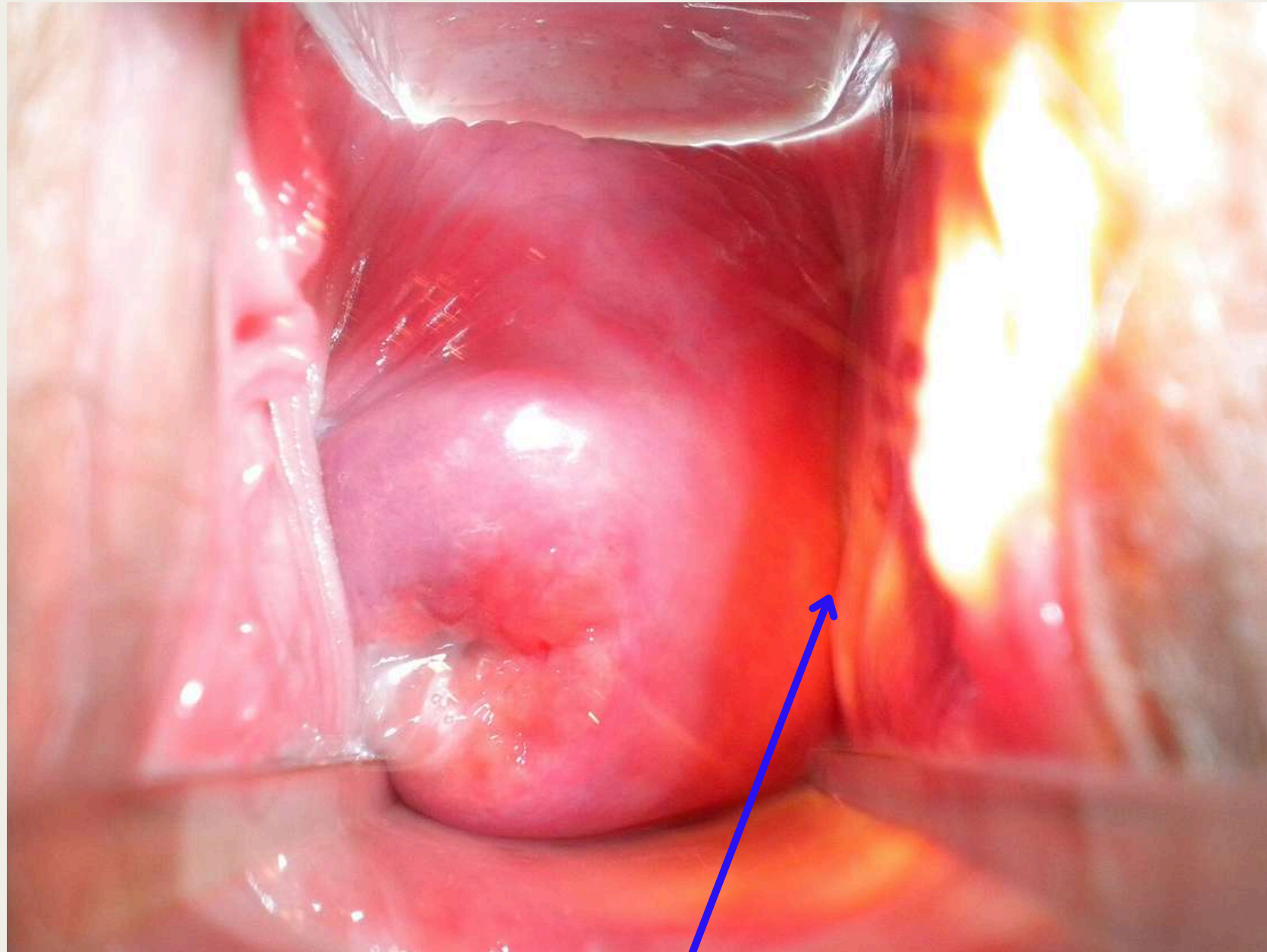

A

## Q1 Identify area A

1. Anterior fornix
2. Posterior fornix
3. Lateral fornix
4. ไม่รู้ฮับ ม่ายไหวล้าา

## Q2 Identify the deepest area

1. Anterior fornix
2. Posterior fornix
3. Lateral fornix
4. ไม่รู้เหมือนกันฮับ ช่วยด้วยยย อี้อ ๓



# 10

## A



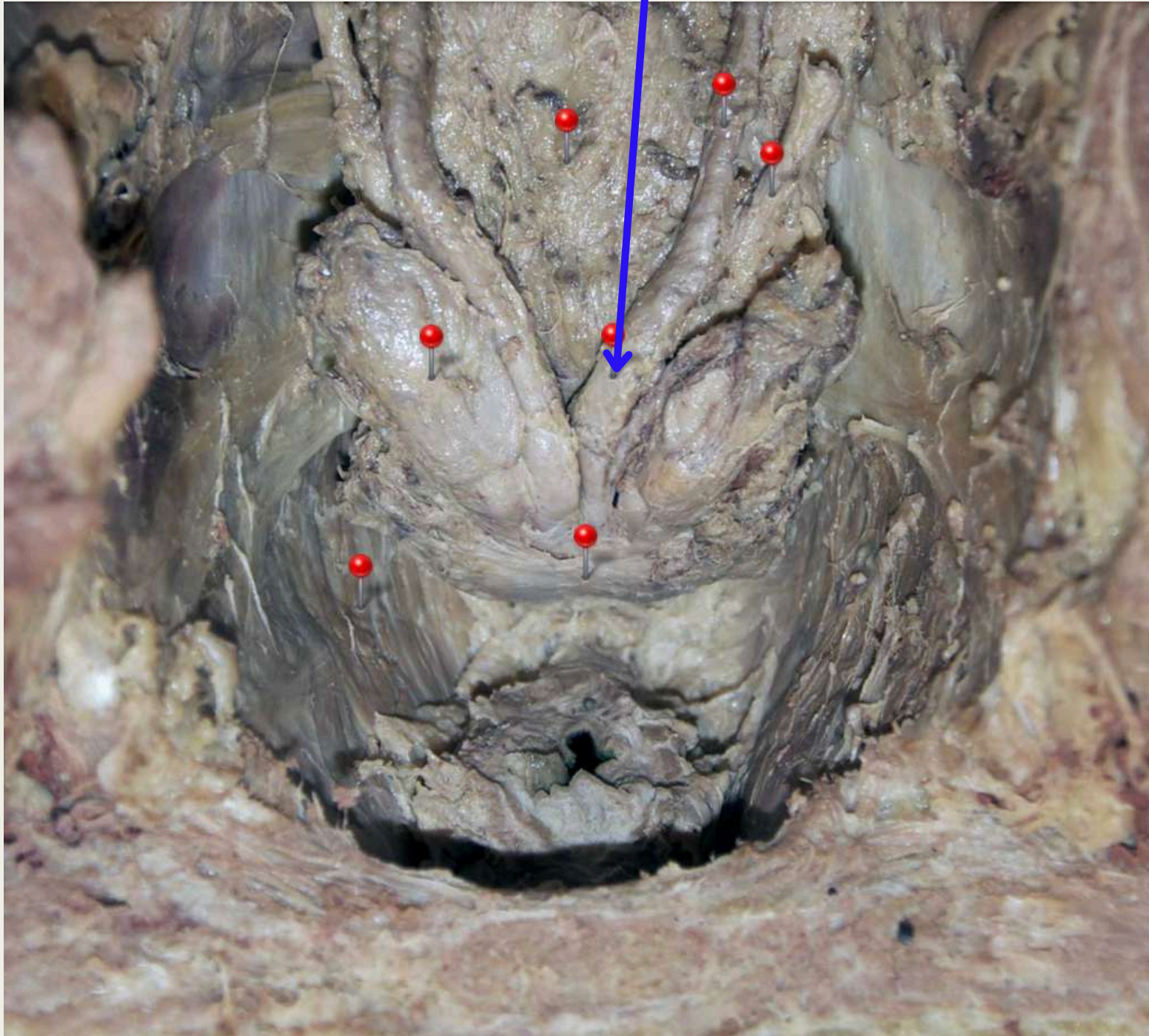

### Q1 Identify structure A

1. Ureter
2. Seminal vesicle
3. Ampulla of Vas deferens
4. Vas efferens

### Q2 Is this structure involved with vasectomy?

1. Yes
2. No



# 11

## A



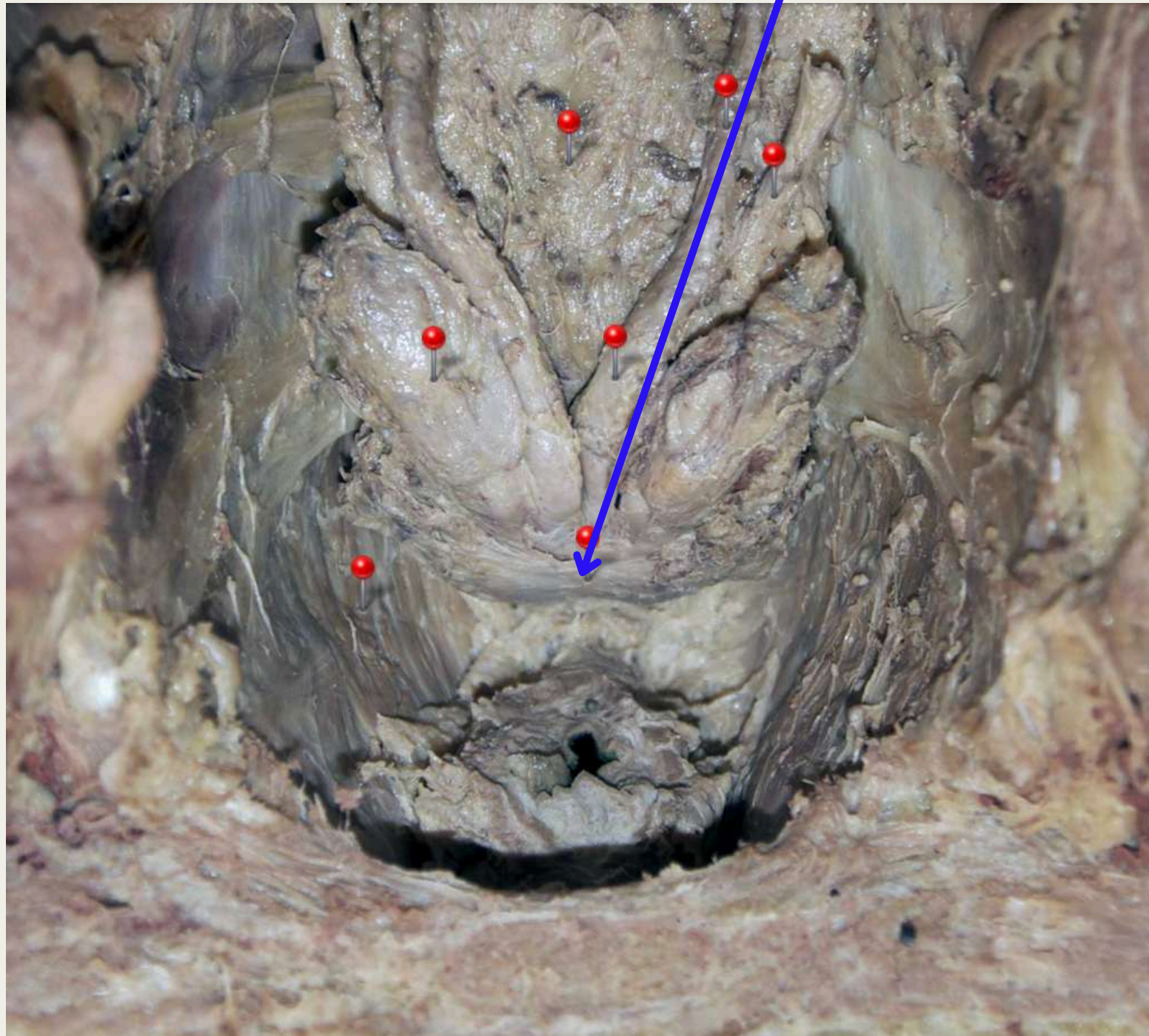

### Q1 Identify structure A

1. Ureter
2. Seminal vesicle
3. Bulbourethral glands
4. Prostate gland

### Q2 Is this structure homologous with Bartholin's gland?

1. Yes
2. No



# 12



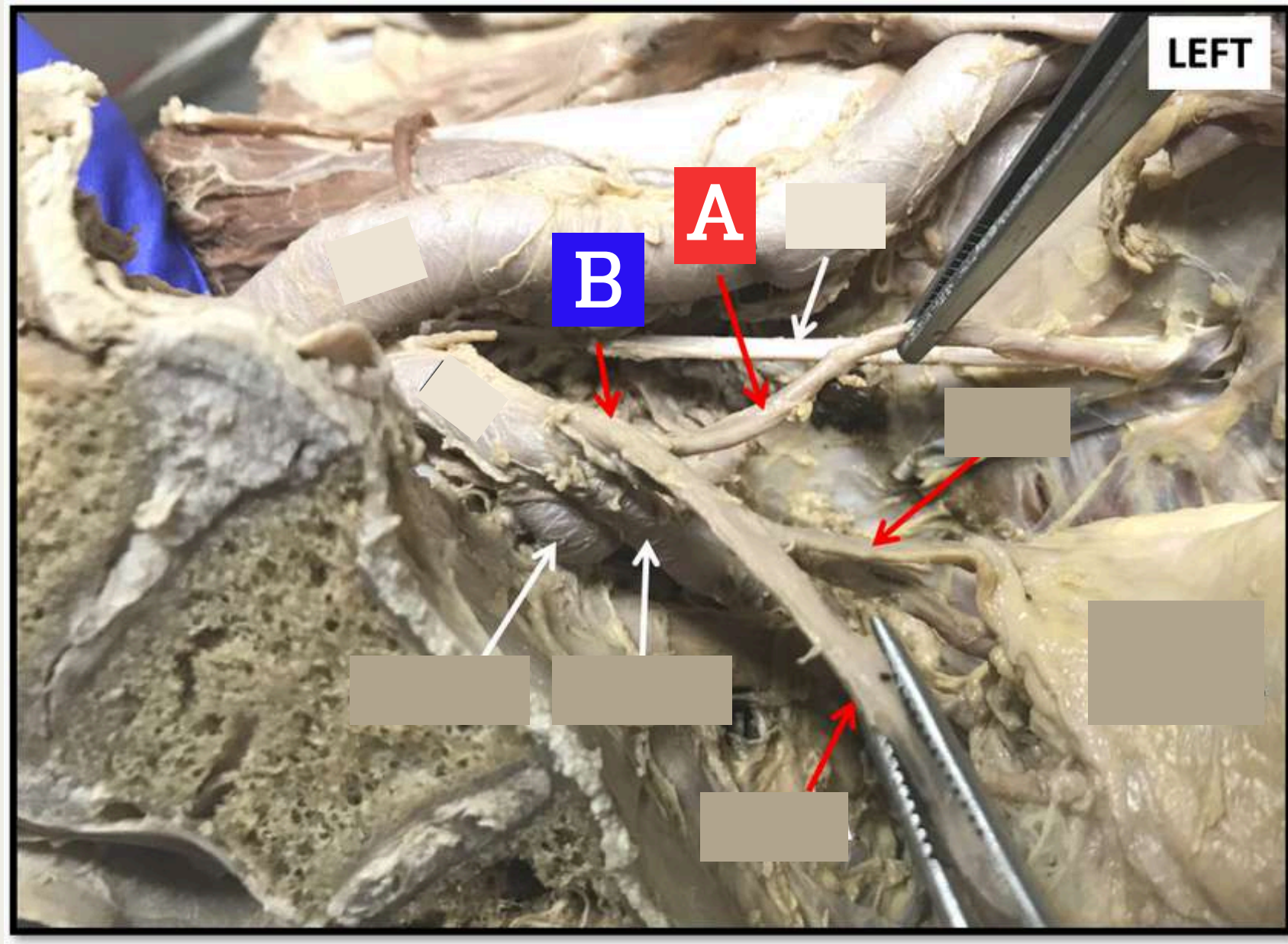

## Q1 Identify structure A

1. Superior vesicle artery
2. Uterine artery
3. Obturator artery
4. Umbilical artery

## Q2 Identify structure B

1. Superior vesicle artery
2. Uterine artery
3. Obturator artery
4. Umbilical artery



# 13

**C** **B** **A**



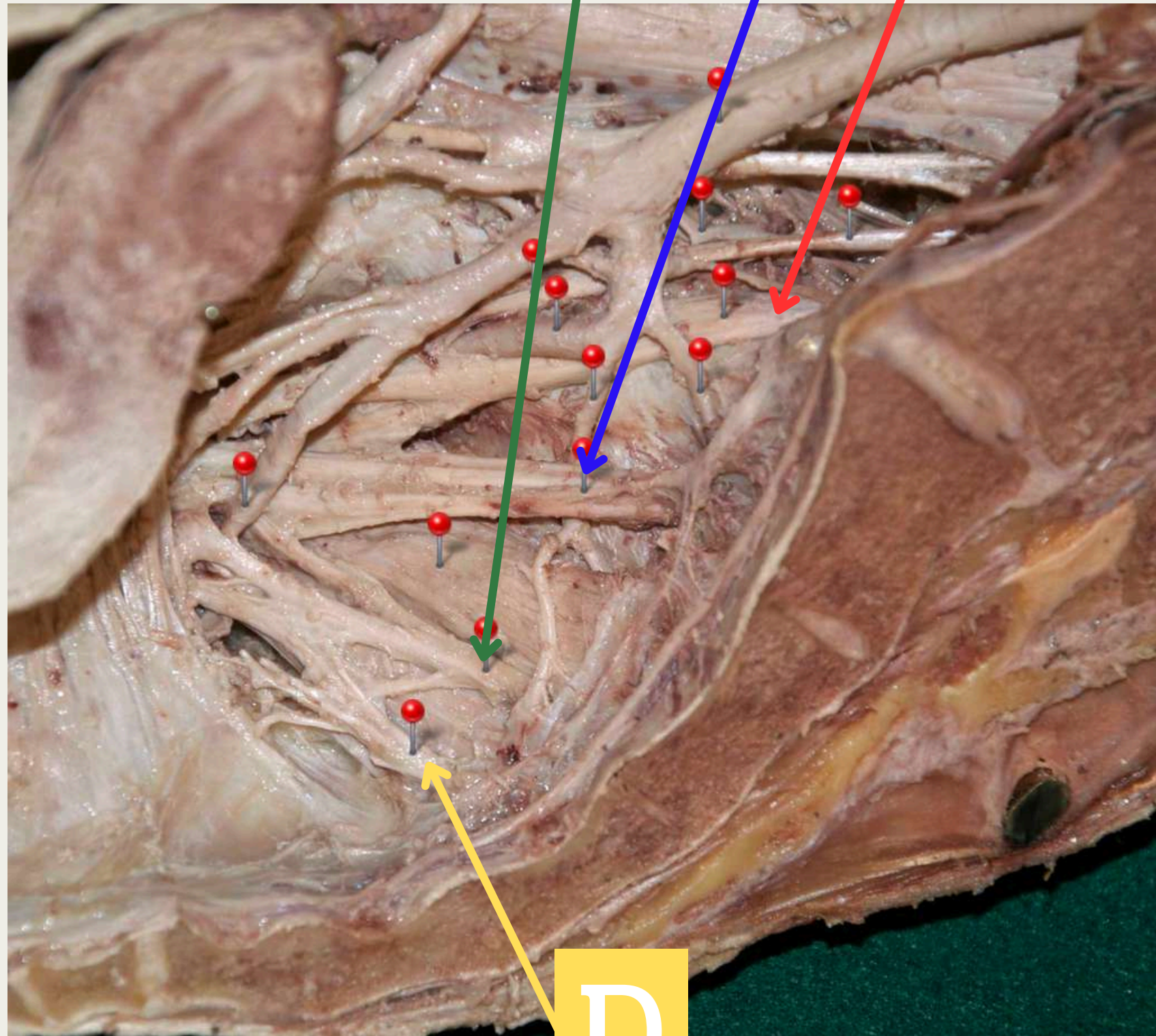

**D**

## Q1 Identify L4-L5

1. A
2. B
3. C
4. D

## Q2 Identify S2

1. A
2. B
3. C
4. D



# 14

**A**



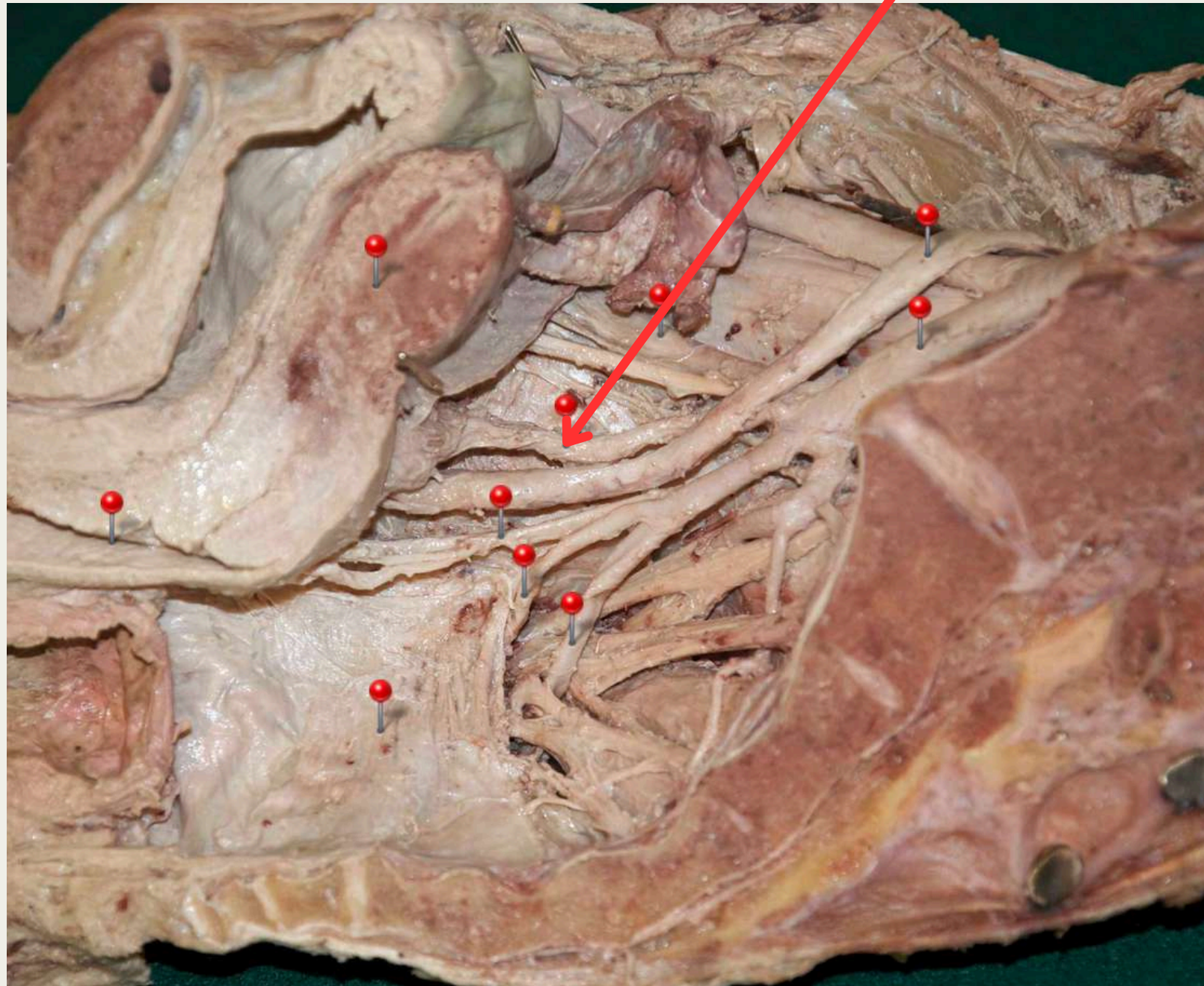

## Q1 Identify structure A

1. Umbilical artery
2. Uterine artery
3. Cardinal ligament
4. Utero-sacral ligament
5. Median umbilical fold

## Q2 Structure A is embedded in which structure?

1. Umbilical artery
2. Uterine artery
3. Cardinal ligament
4. Utero-sacral ligament
5. Median umbilical fold



# 15



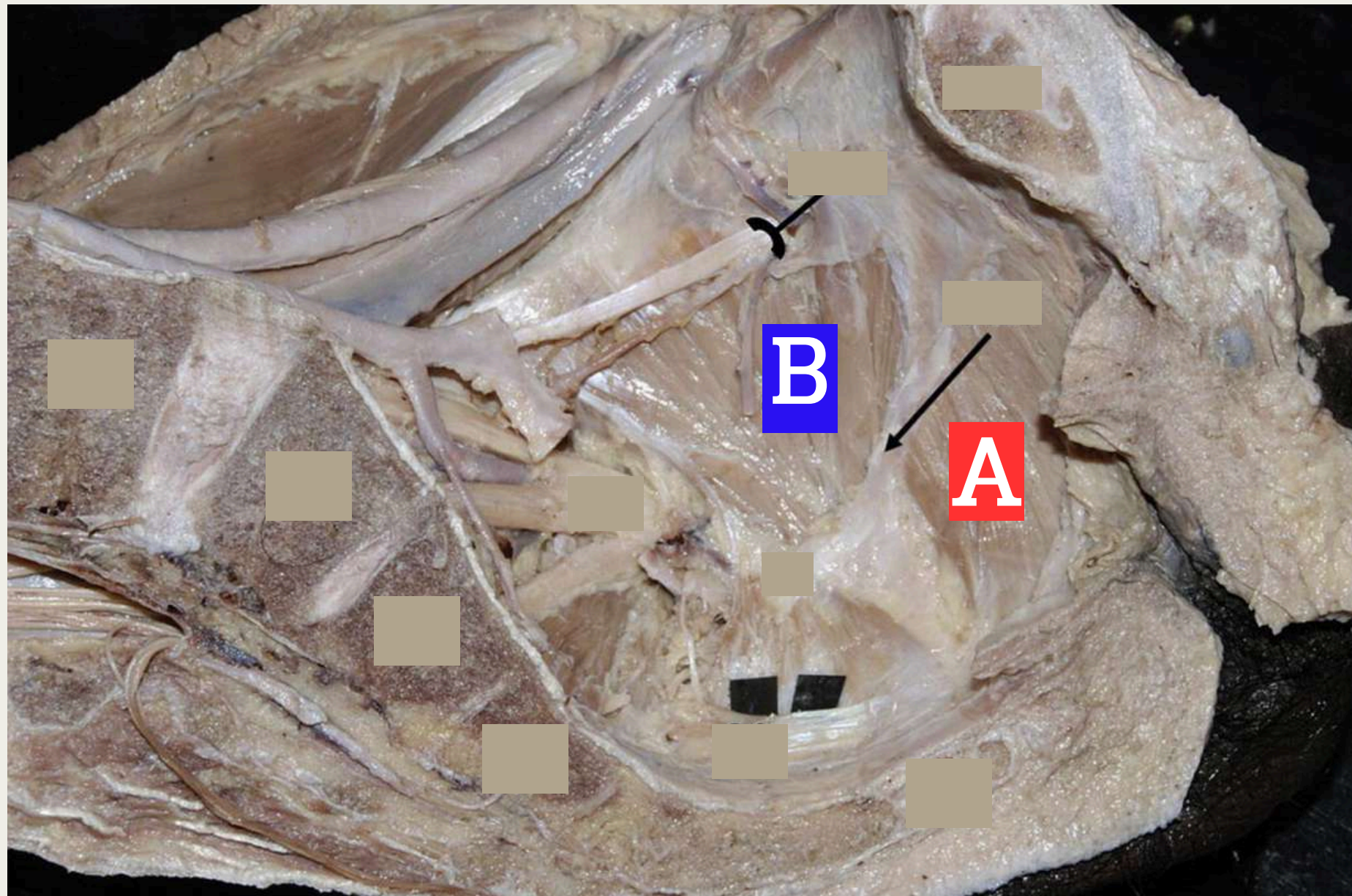

## Q1 Identify structure A

1. Levator ani
2. Obturator internus
3. Piriformis
4. Coccygeus

## Q2 Identify structure B

1. Levator ani
2. Obturator internus
3. Piriformis
4. Coccygeus



# 16



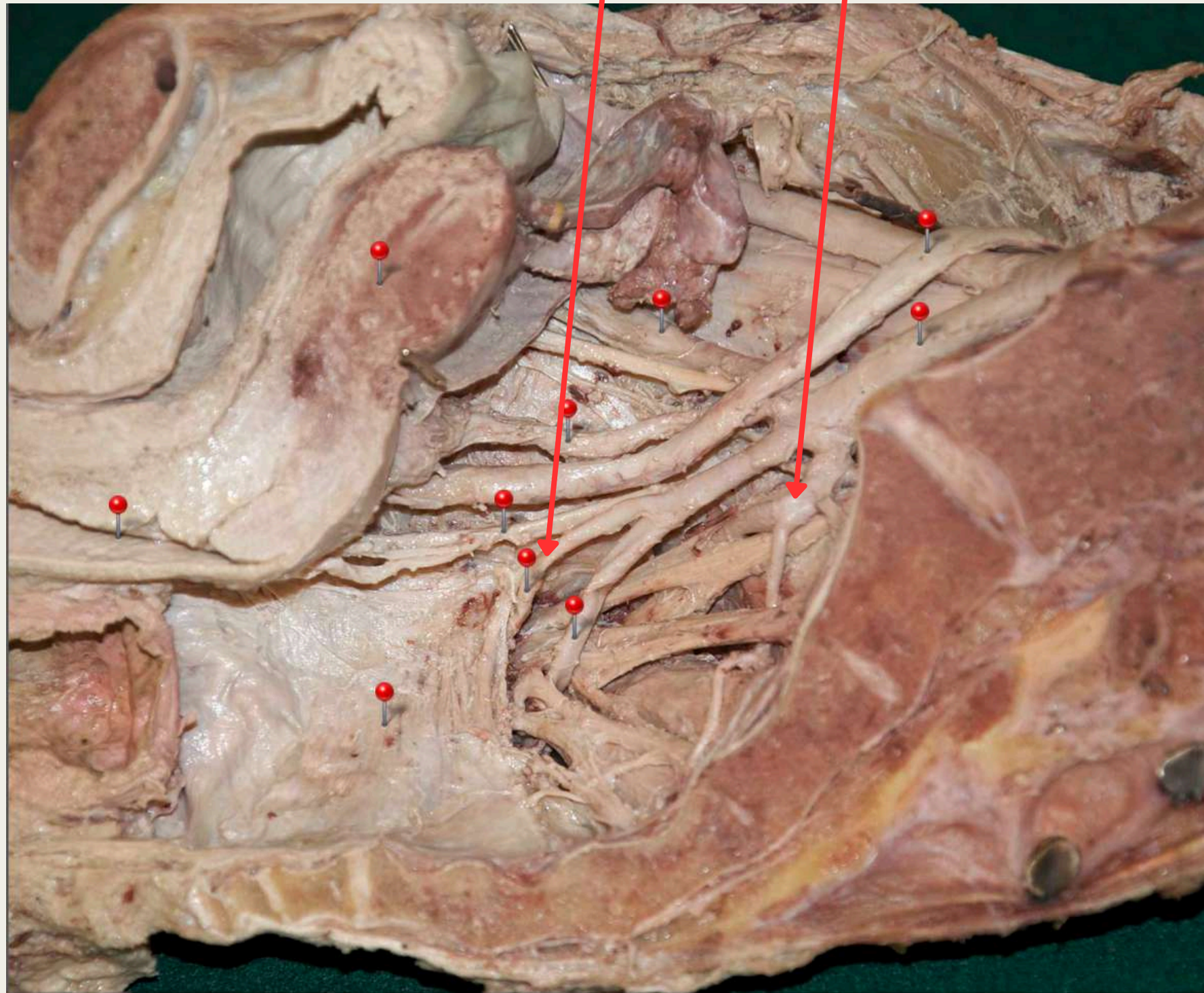

## Q1 Identify area A

1. Internal pudendal artery
2. Pudendal nerve
3. Inferior epigastric artery
4. Superior Gluteal artery

## Q2 Identify area B

1. Inferior Gluteal artery
2. Superior Gluteal artery
3. Vaginal artery
4. Middle rectal artery



# 17



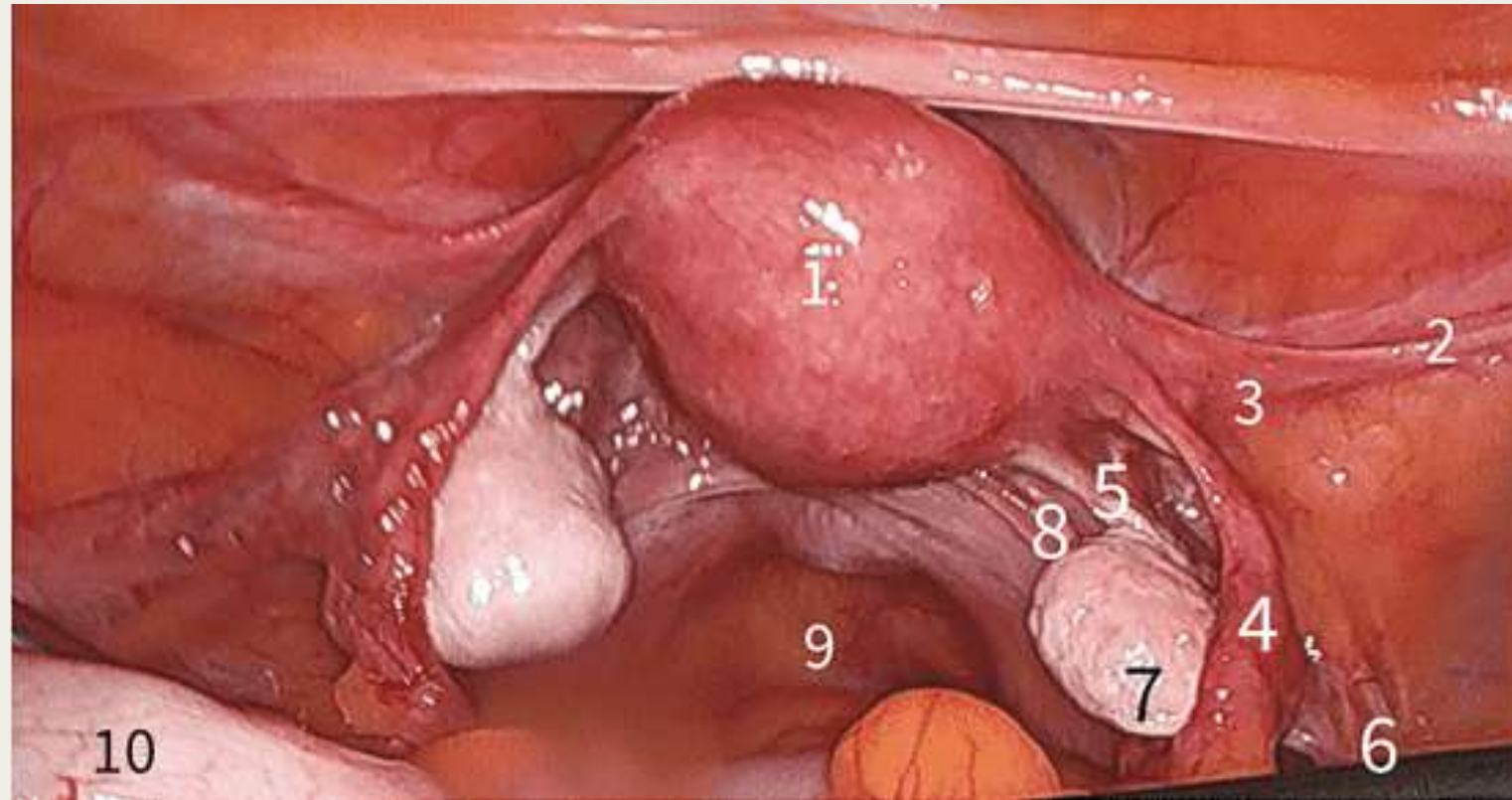

A

## Q1 Identify number 8

1. Uterosacral ligament
2. Cardinal ligament
3. Round ligament
4. Ovary ligament



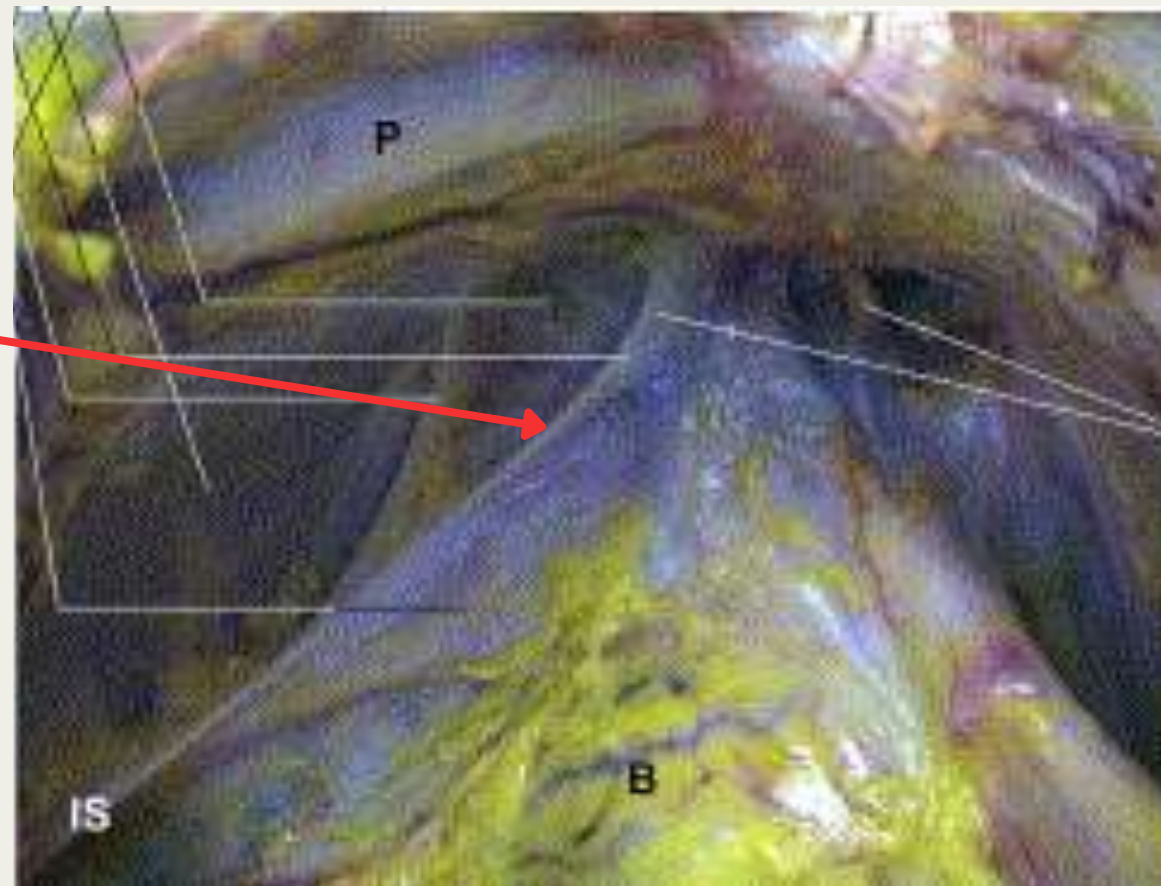

B

## Q2 Identify red arrow

1. Lateral rectal fascia
2. Lateral ligament
3. Tendinous arch of levator ani
4. Tendinous arch of pelvic fascia



# 18

B

A



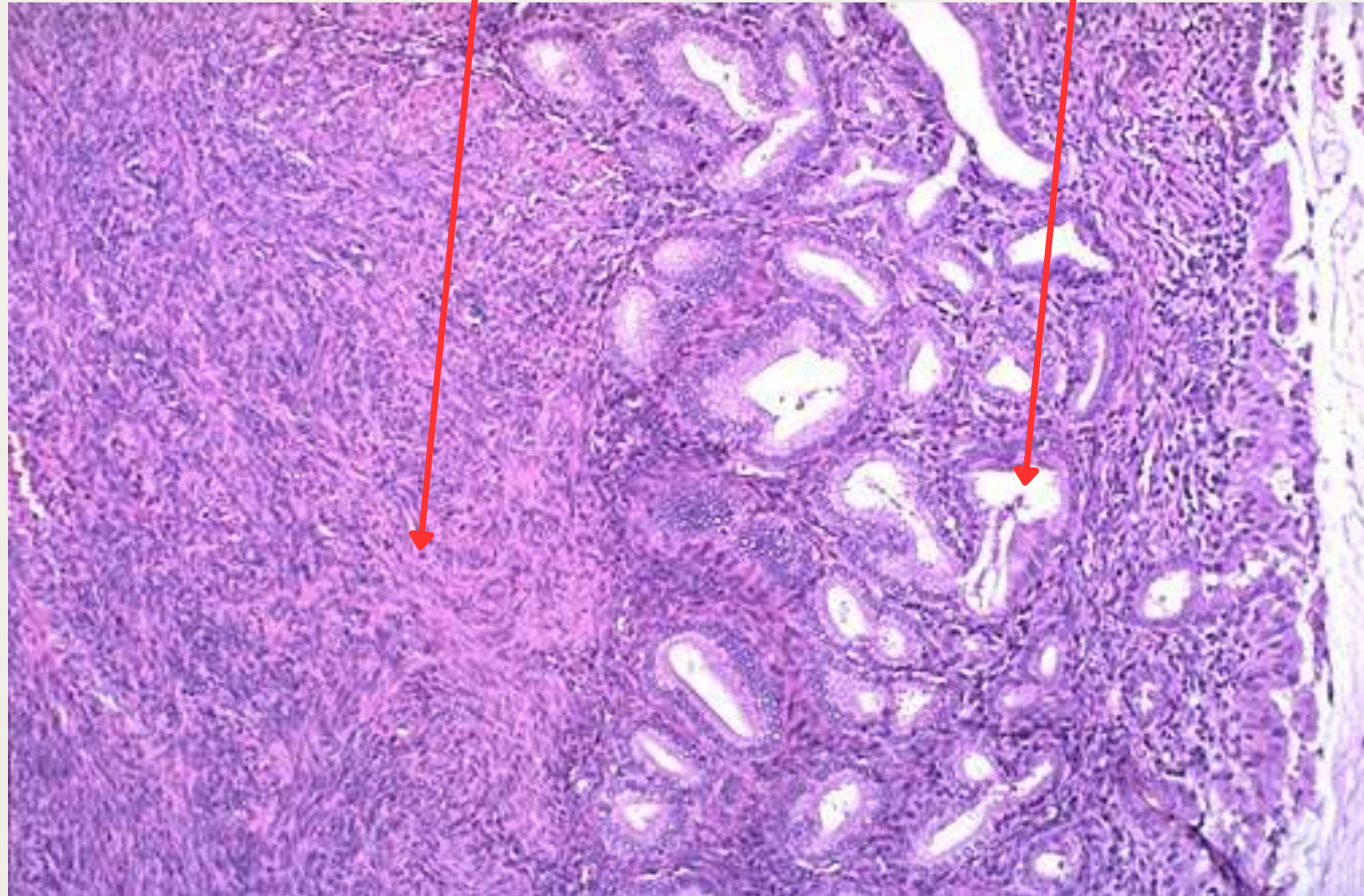

## Q1 Identify area A

1. Menstrual
2. Mid Secretory phase
3. Late Secretory phase
4. Early Secretory phase

## Q2 Identify area B

1. Perimetrium
2. Myometrium
3. Endometrium (non-lactating)
4. Endometrium (Lactating)



# 19



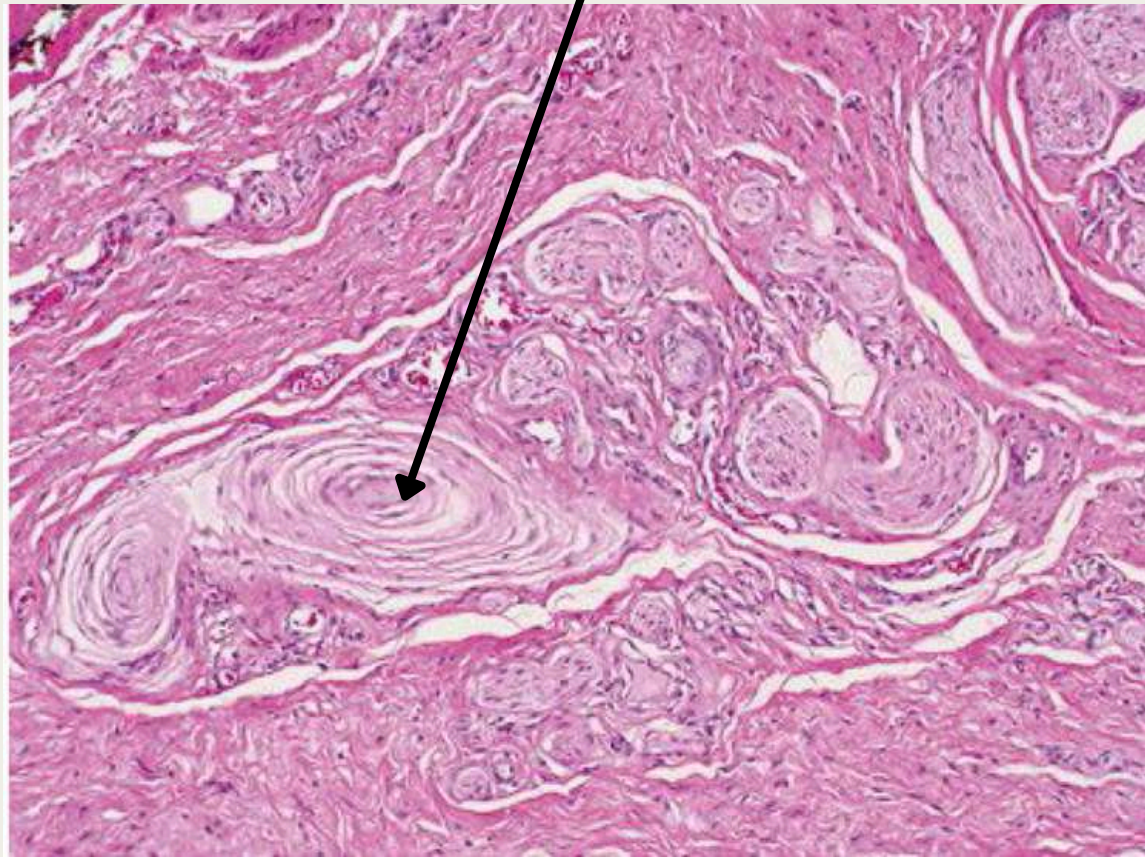

I



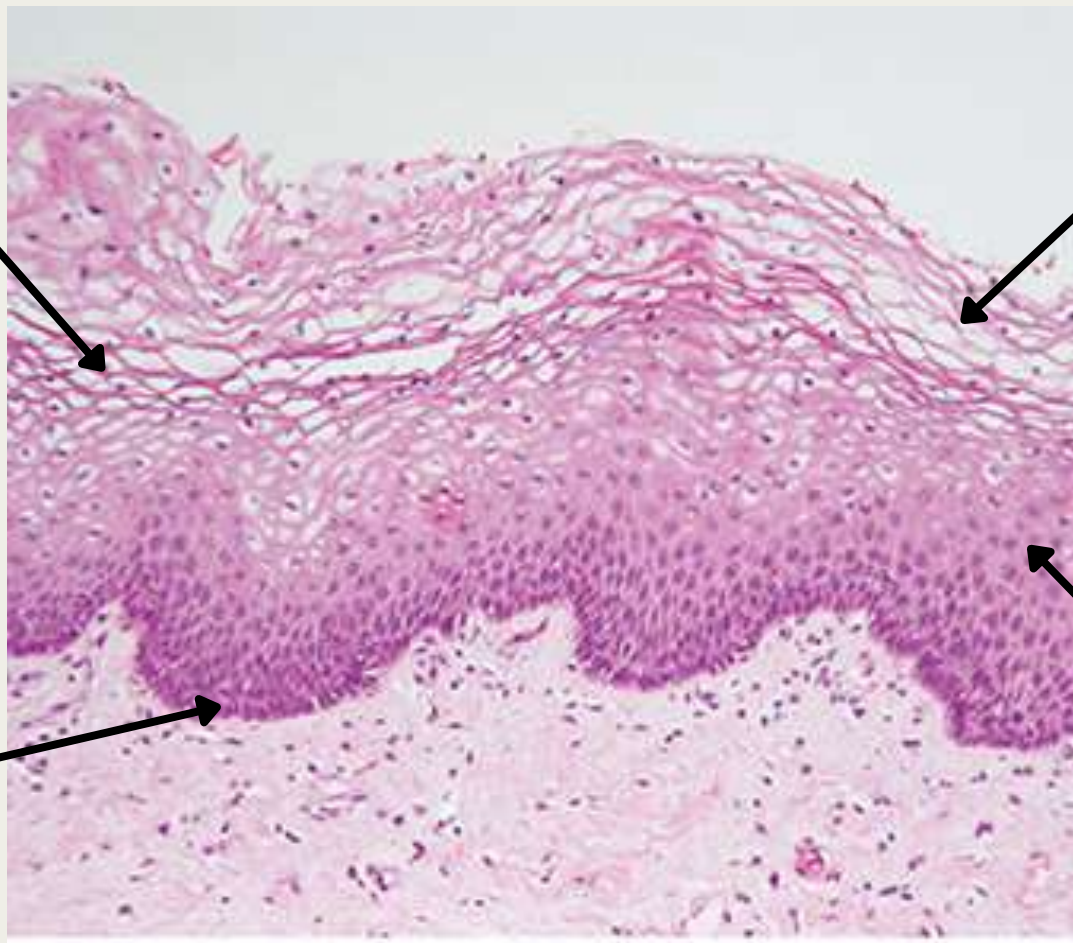

II

III

IV

## Q1 what is its function?

1. Proprioception
2. Hot sensing
3. Deep pressure and Vibration sensing
4. Cold sensing

## Q2 Identify Basal layer

1. I
2. II
3. III
4. IV



# 20



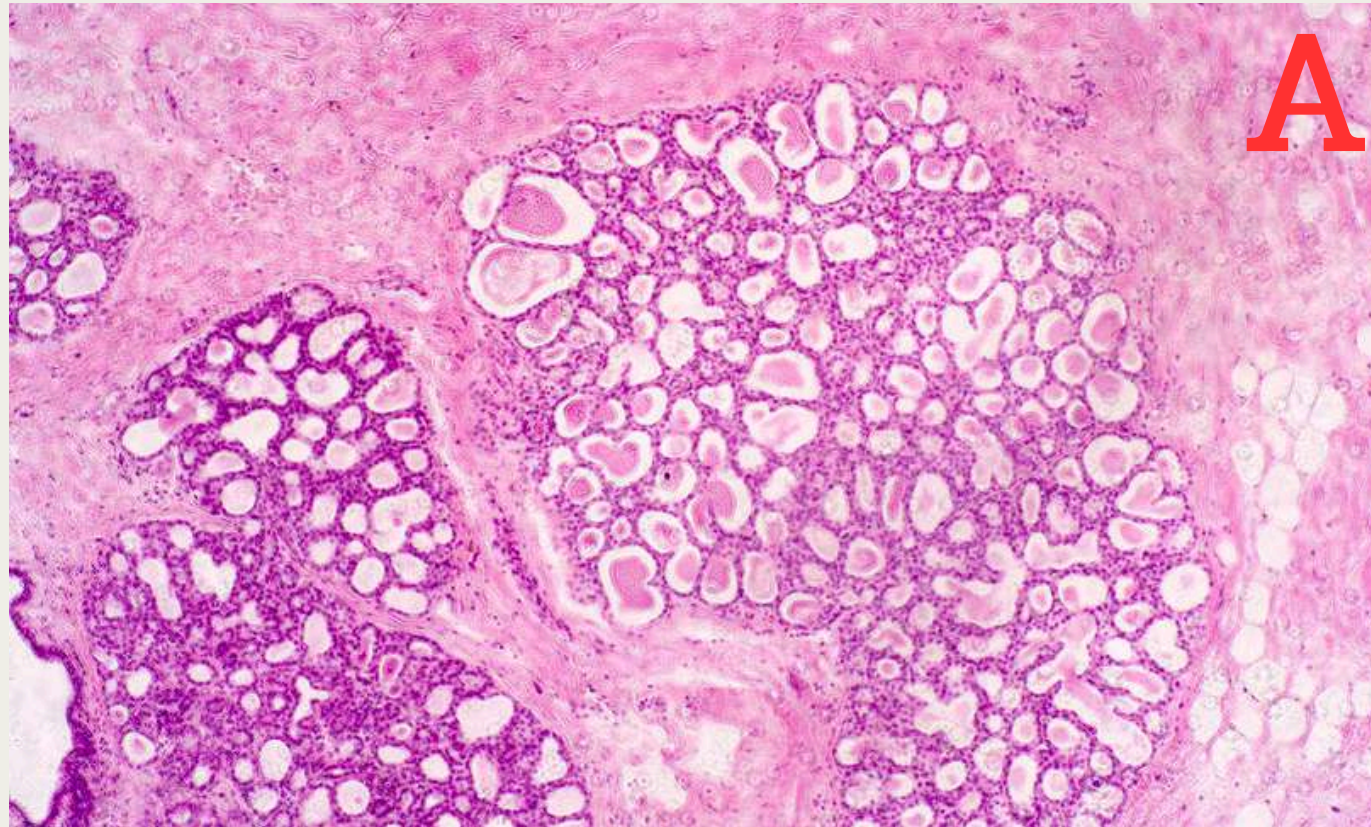

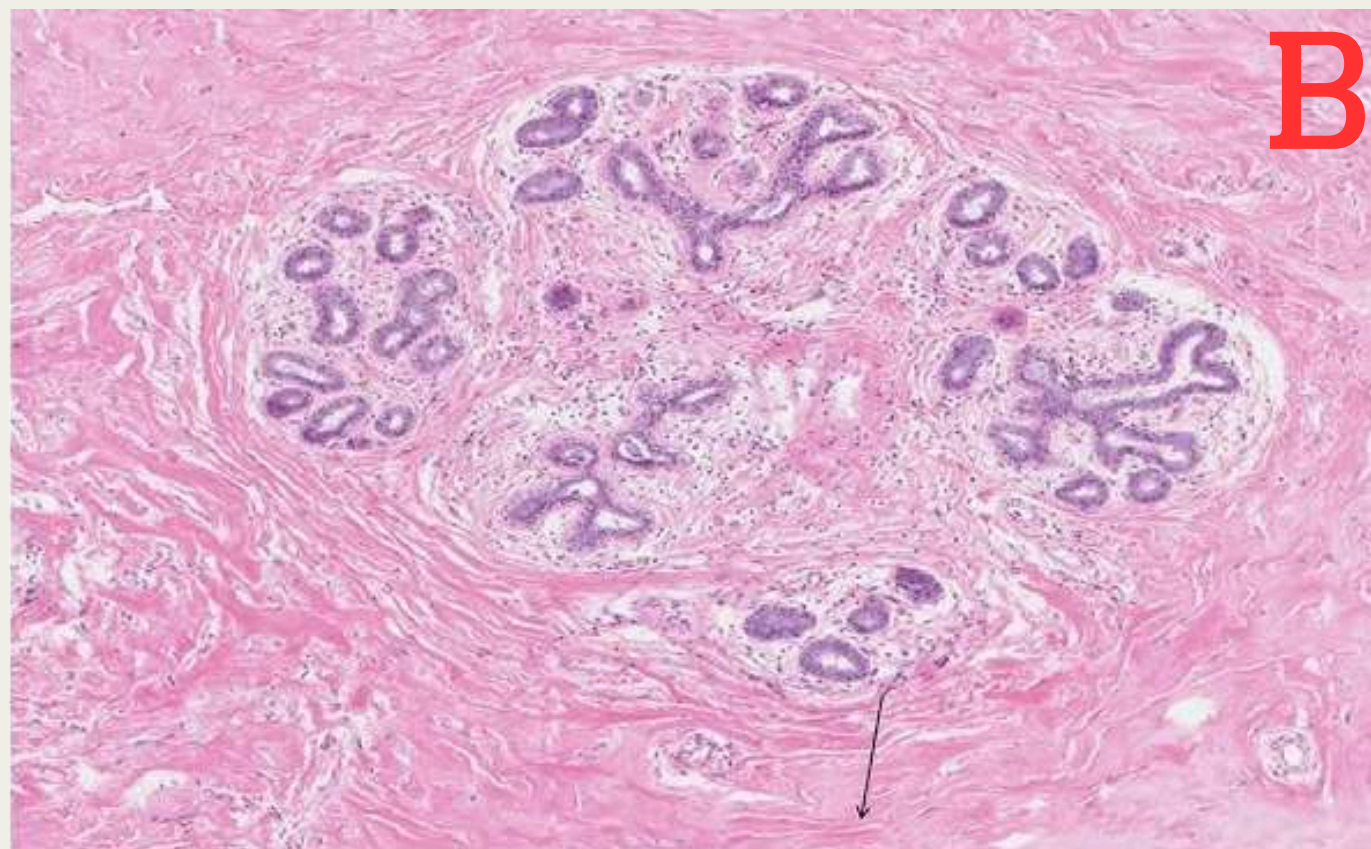

## Q1 Identify area A

1. Inactive phase
2. Active, non-lactating
3. Active, lactating
4. All of above is wrong

## Q2 Identify area B

1. Inactive phase
2. Active, non-lactating
3. Active, lactating
4. All of above is wrong

# 21



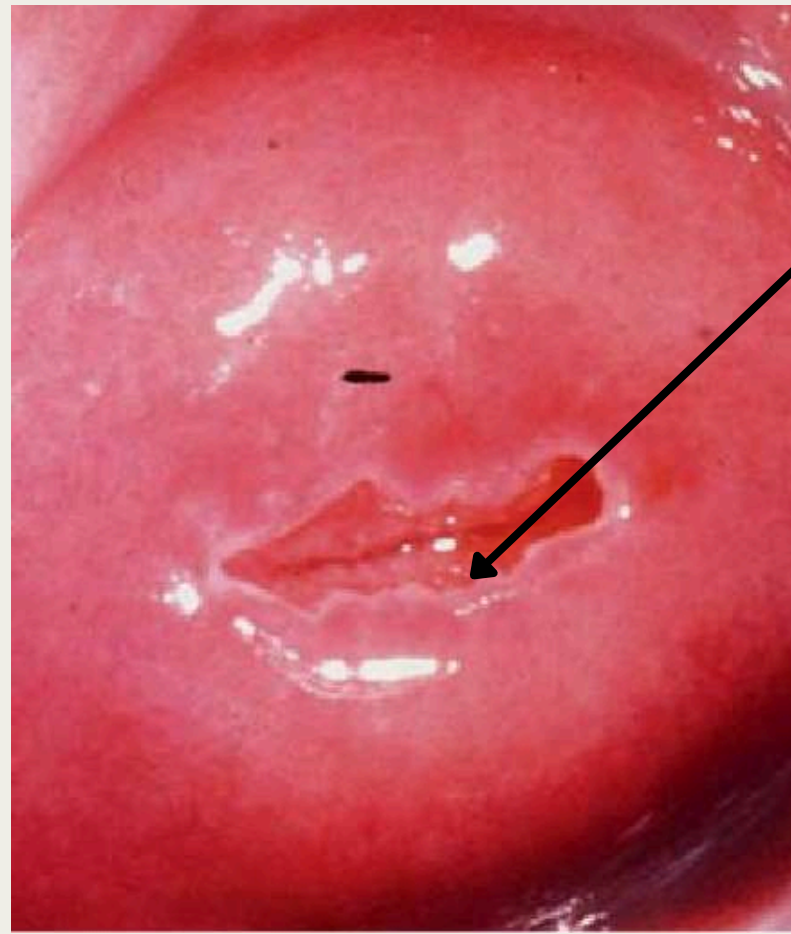

A

B



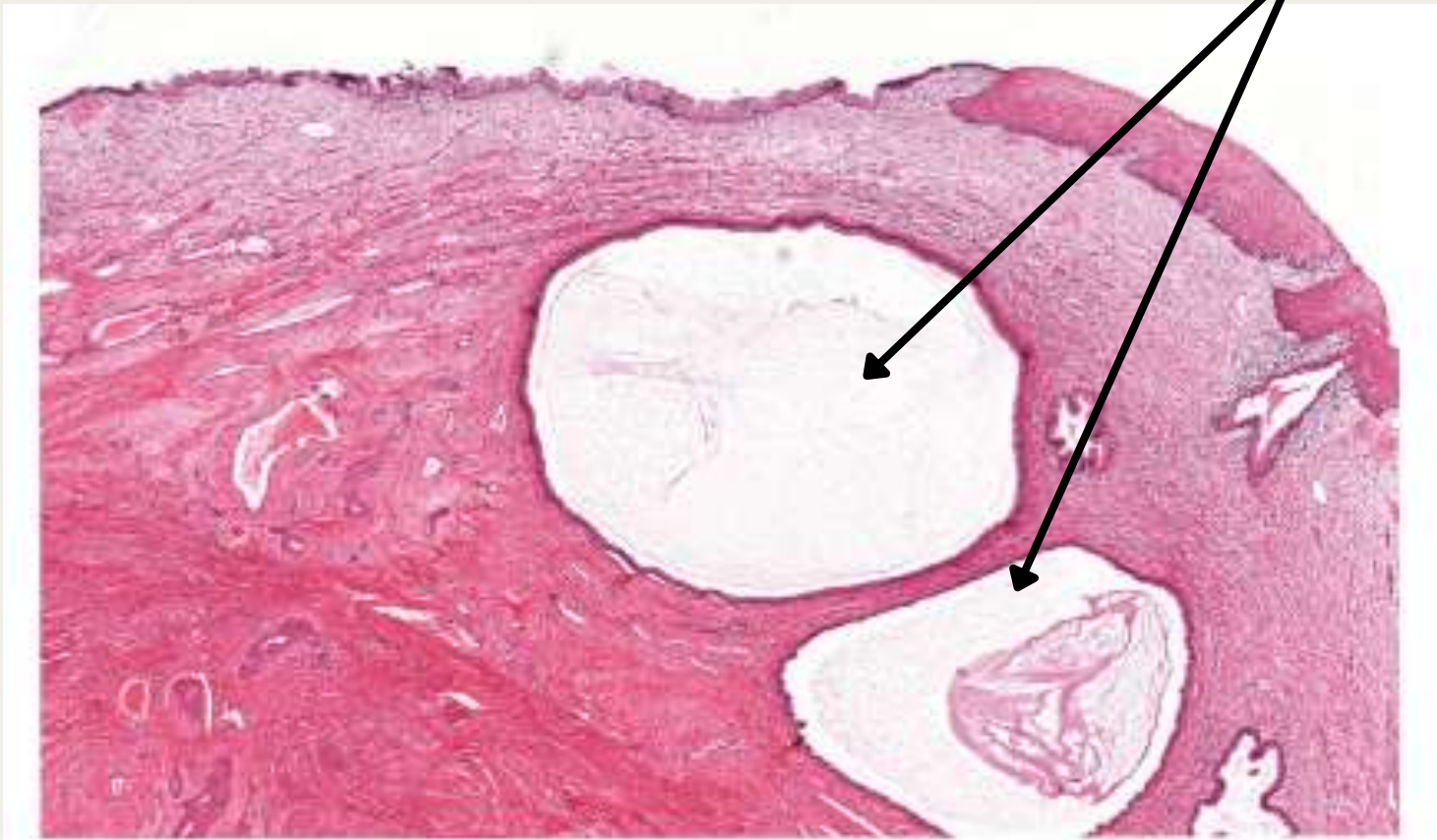

## Q1 Identify area A

1. Transition zone of cervix
2. Transformation zone of cervix
3. Transduction zone of cervix
4. Transportation zone of cervix

## Q2 Identify structure B

1. External os
2. Follicle atresia
3. Nabothian cyst
4. Vaginal fornix



# 22



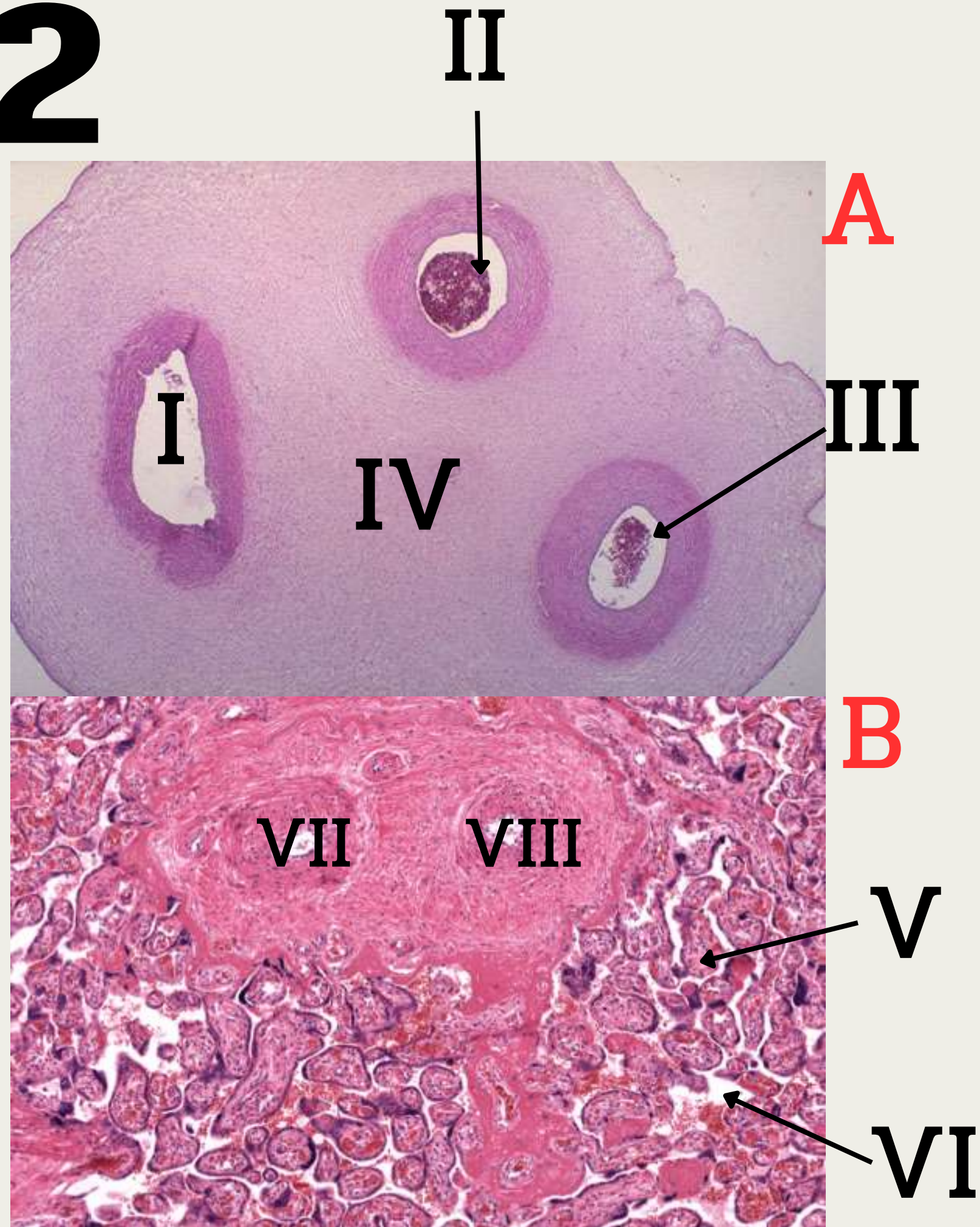

## Q1 Identify umbilical vein

1. I
2. II
3. III
4. IV

## Q2 Identify intervillous space

1. V
2. VI
3. VII
4. VIII



# 23



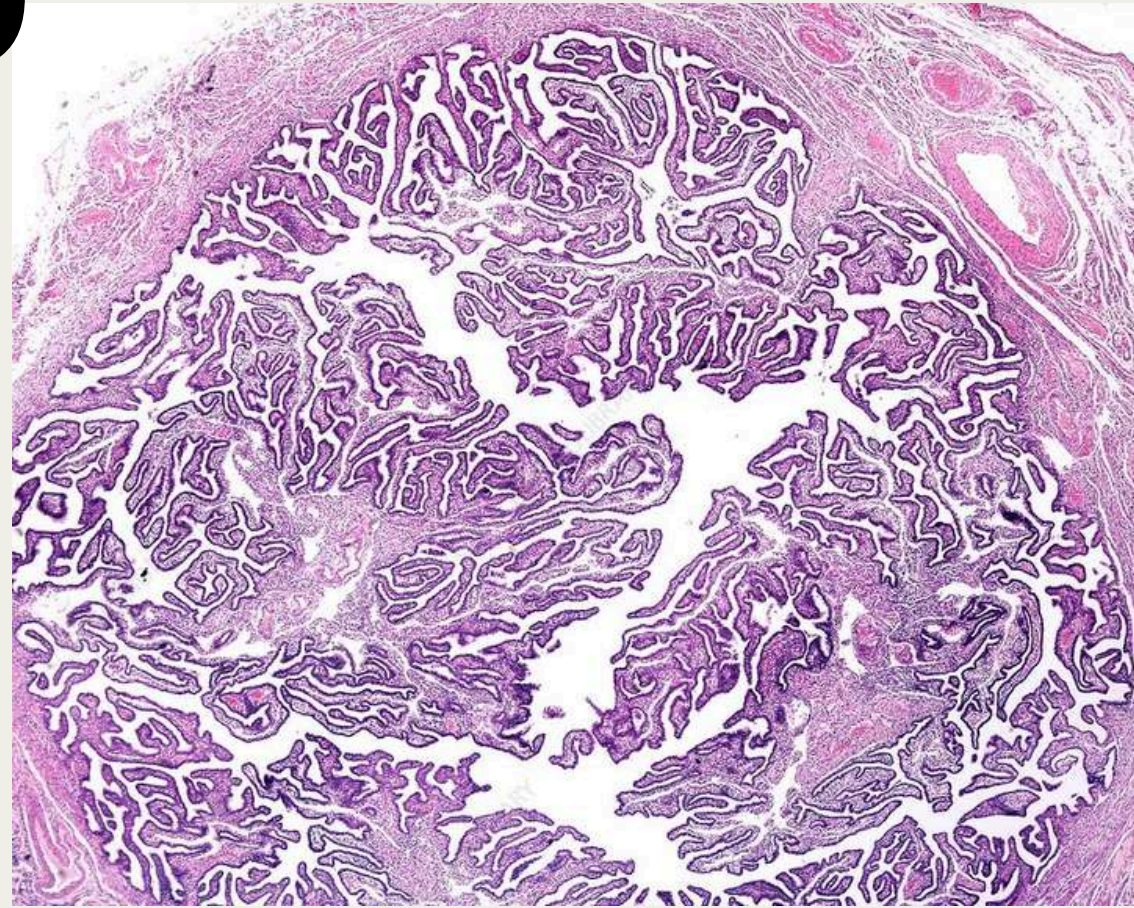

**A**



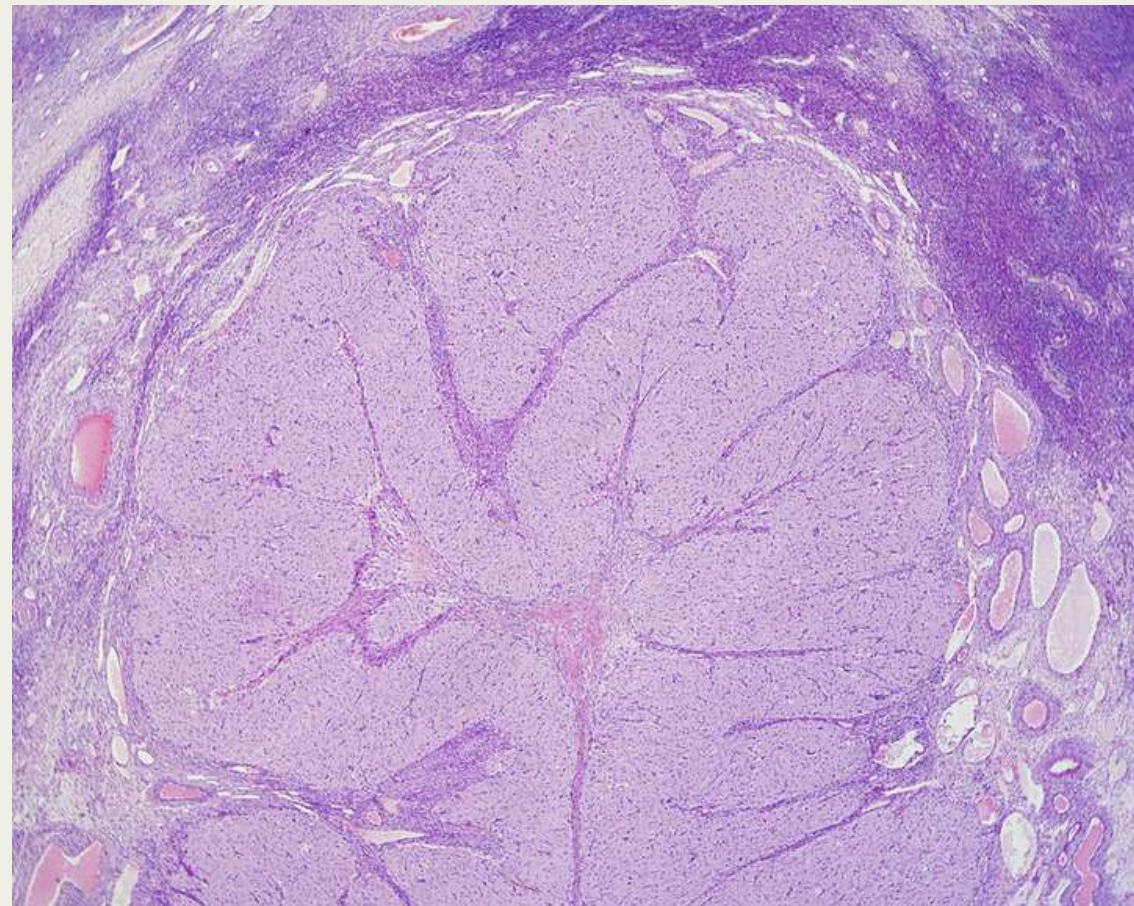

**B**

## Q1 Identify area A

1. Isthmic
2. Intramural
3. Ampulla of uterine tube
4. Fimbria

## Q2 Identify area B

1. Follicular atresia
2. Corpus luteum
3. Corpus albicans
4. Primordial follicle

# 24



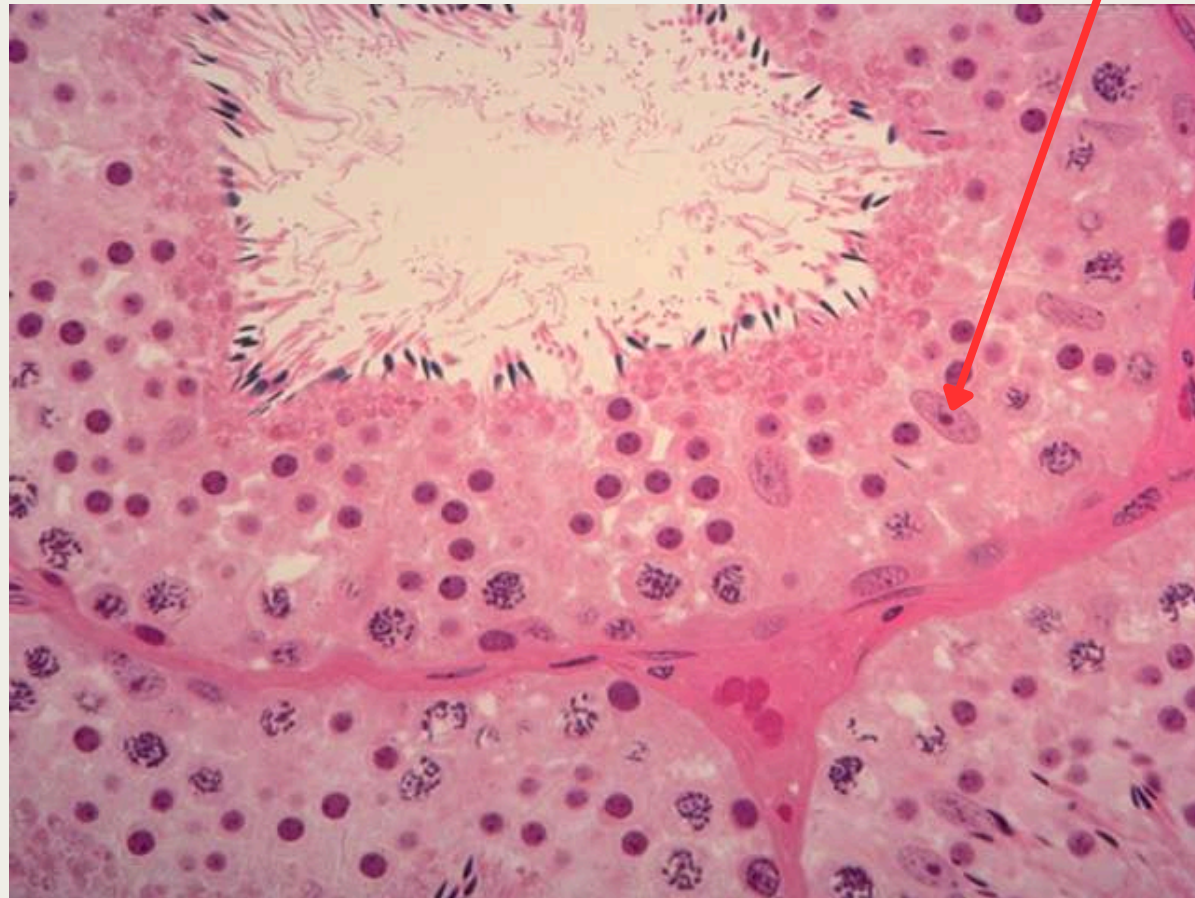

## Q1 Identify red arrow

1. Sertori cell
2. Spermatid
3. Primary follicle
4. Secondary follicle



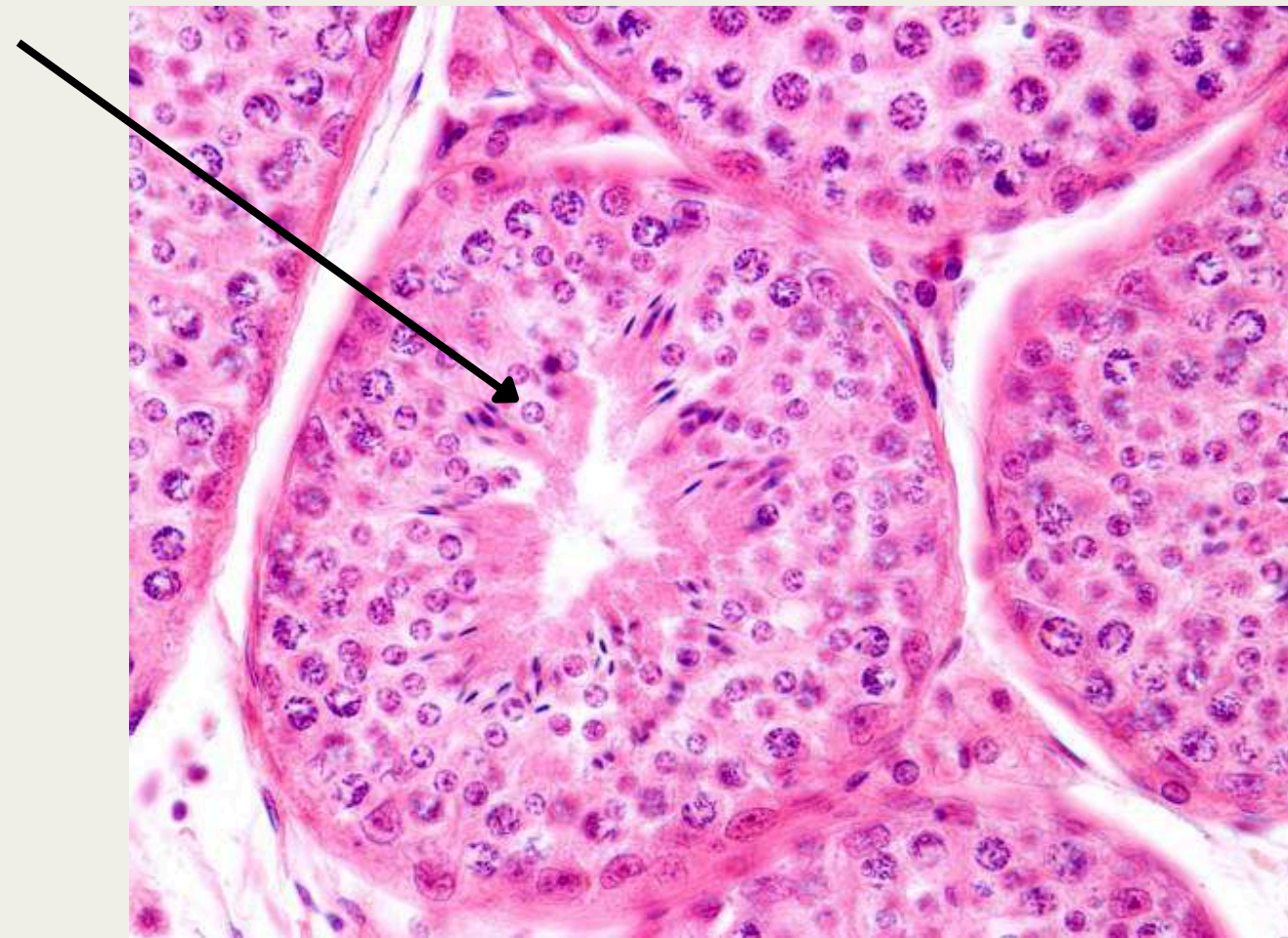

## Q2 Which spermiogenic development has in black arrow?

1. Mitosis
2. Meiosis I
3. Meiosis II
4. Spermiogenesis



# 25

**A**



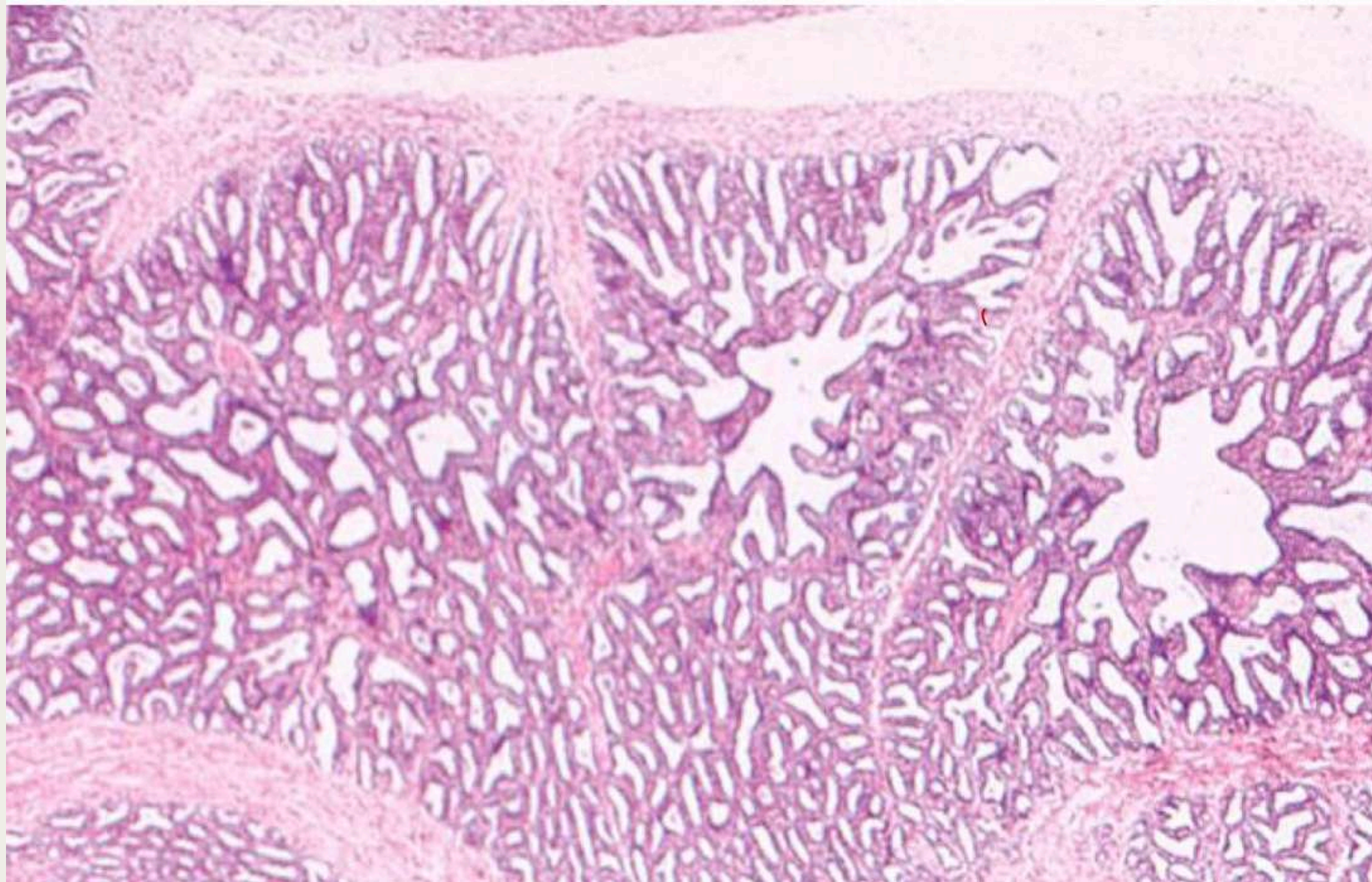

## Q1 Identify area A

1. Prostate gland
2. Seminal Vesicle
3. Vas deferens
4. Ejaculatory duct

## Q2 What is its function?

1. Zinc
2. Citric acid
3. Fibrinolysin
4. Fructose



# 26

A



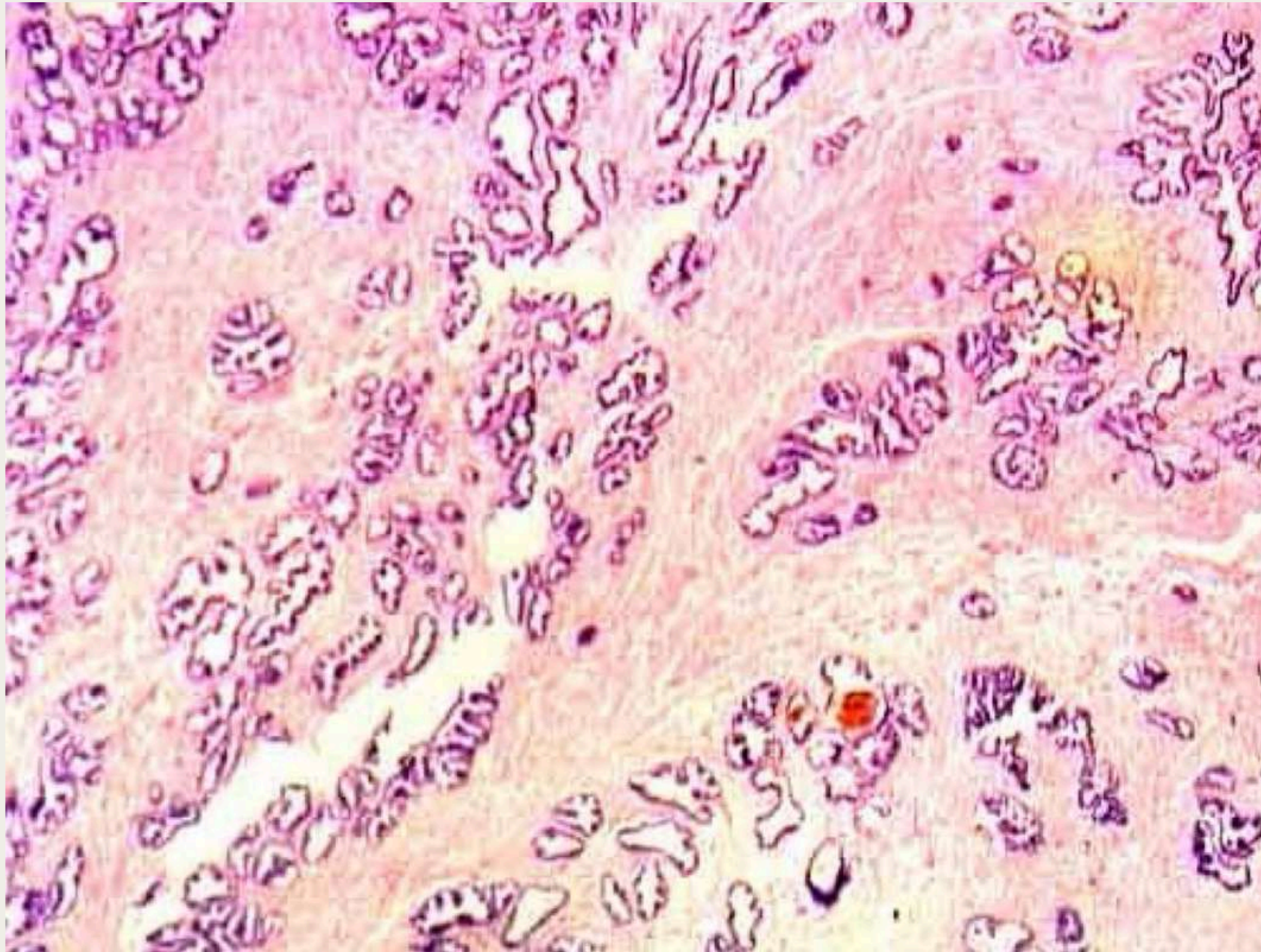

## Q1 Identify area A

1. Seminal vesicle
2. Prostate gland
3. Ejaculatory duct
4. Vas deferens

## Q2 Which one is true about this structure?

1. corpora spongiosus
2. Fibromuscular stroma
3. pseudostratified columnar in general
4. Inclusion body



# 27

A



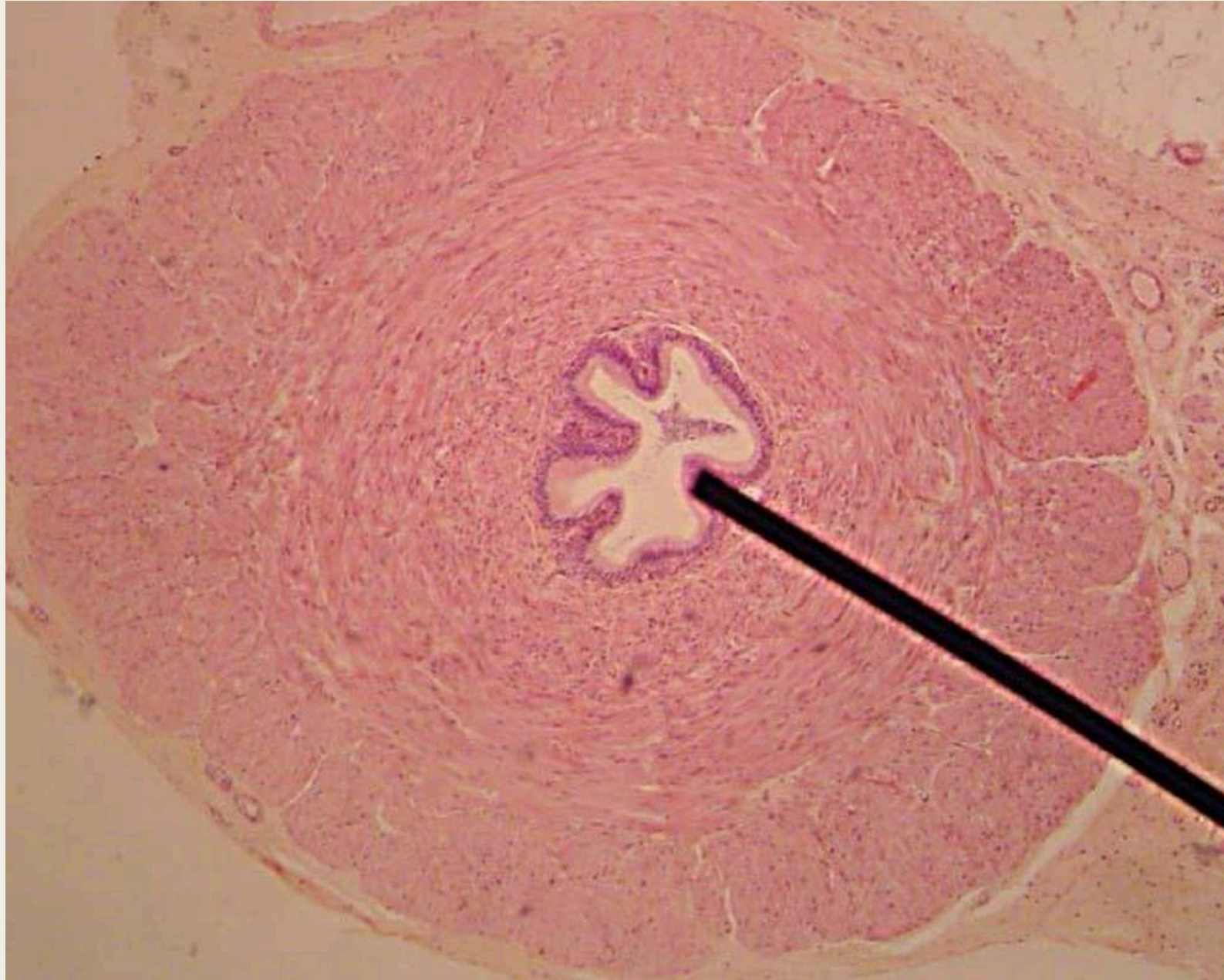

## Q1 Identify area A

1. Ampulla
2. Prostate gland
3. Seminal Vesicle
4. Vas deferens

## Q2 Which one is correct about this structure?

1. Outer circular
2. Middle longitudinal
3. Inner circular
4. mixed type



# 28

**A**



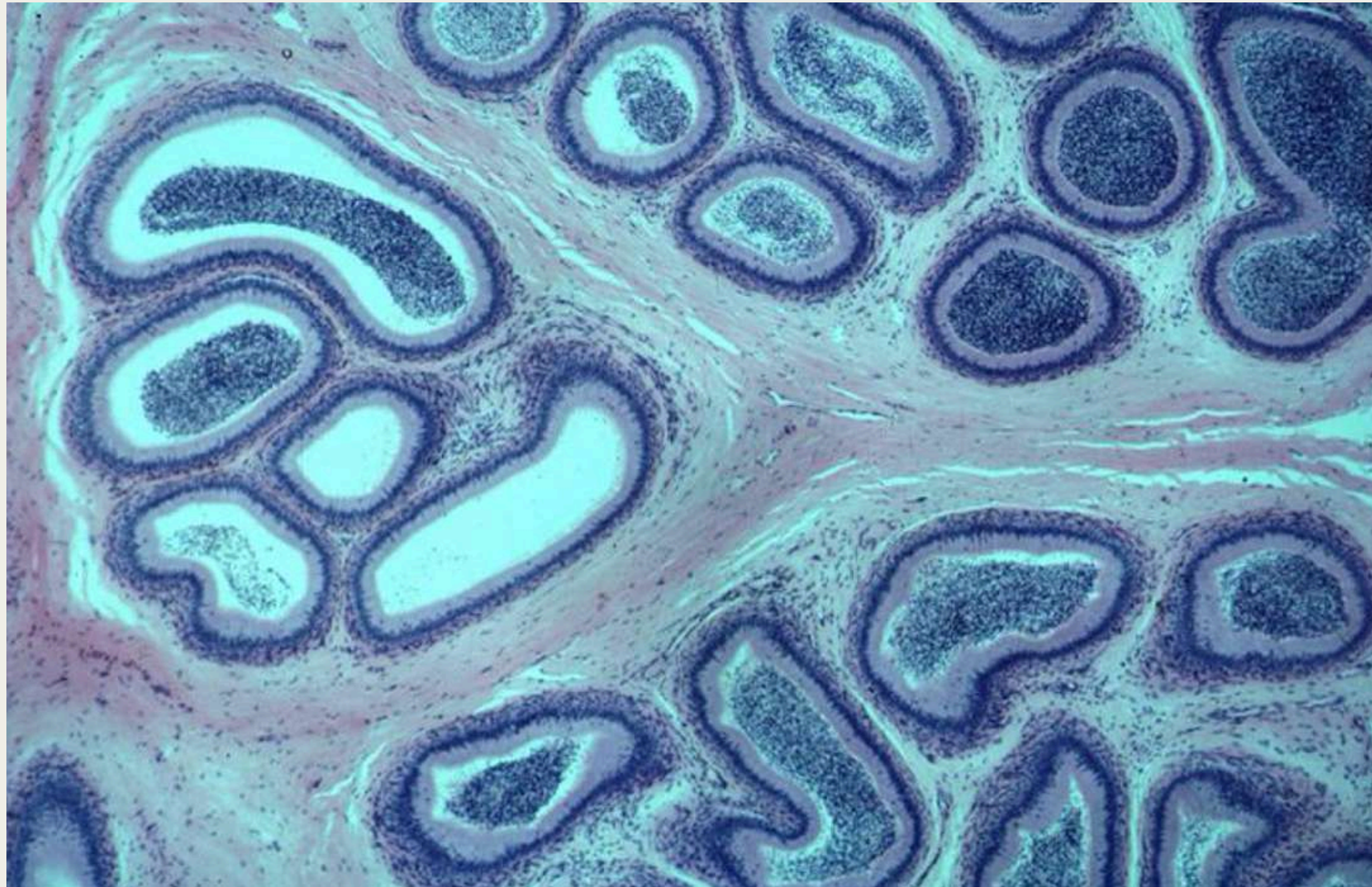

## Q1 Identify area A

1. Rete testis
2. Epididymis
3. Vas deferens
4. Efferent ductule

## Q2 What is its apical modification?

1. Stereocilia
2. Cilia and microvilli
3. microvilli
4. flagellum



# 29

A



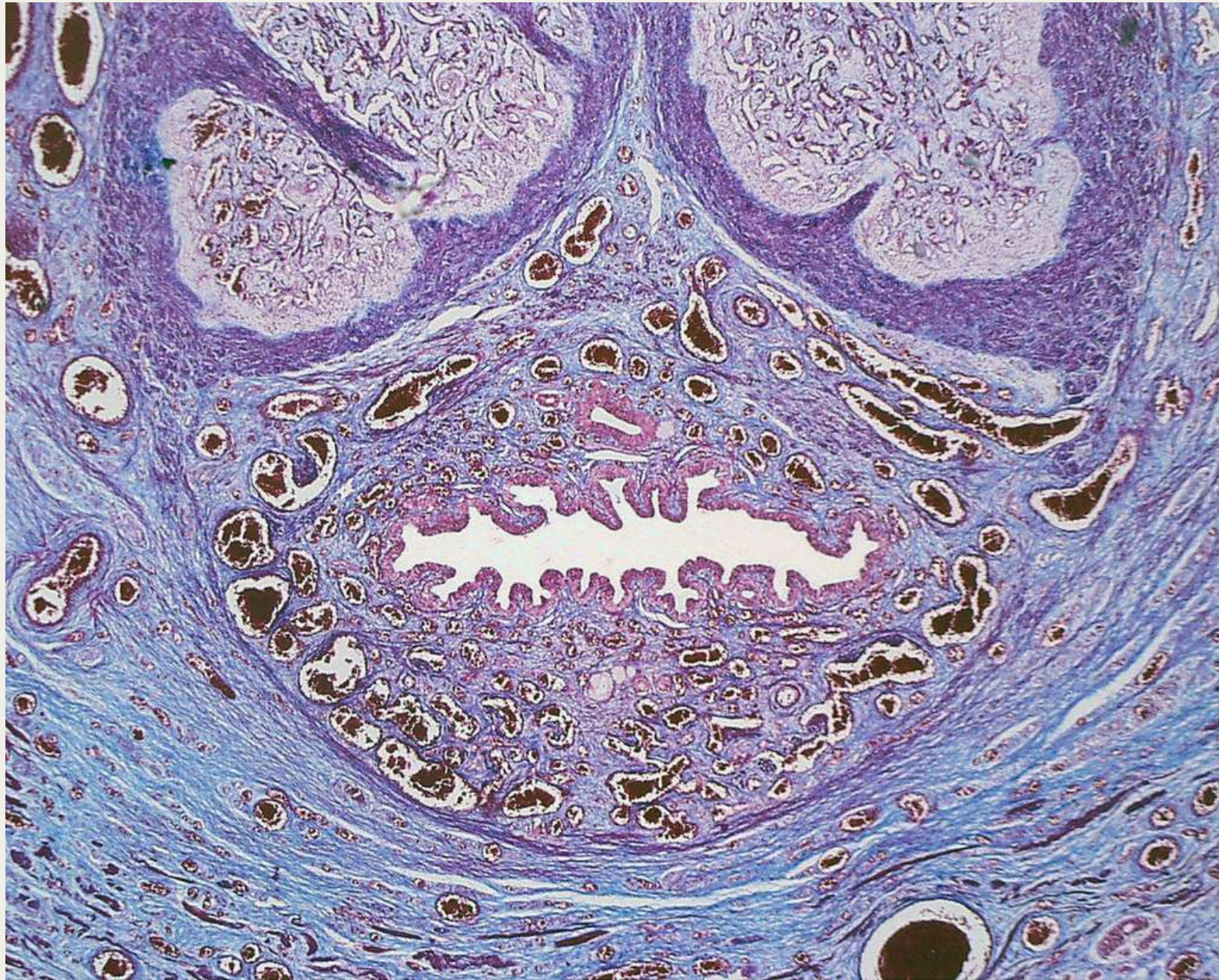

## Q1 Identify area A

1. Penile urethra
2. Prostatic urethra
3. Cavernous urethra
4. Vas deferens

## Q2 What is its epithelium type

1. Pseudostratified columnar epithelium
2. Transitional epithelium
3. Stratified squamous epithelium
4. Cuboidal epithelium